Center for Reconstructive Urethral Surgery



GUIDO BARBAGLI M.D.

Arezzo - ITALY

e-mail: info@urethralcenter.it Website: www.urethralcenter.it

Two-stage urethroplasty

Two-stage urethroplasty

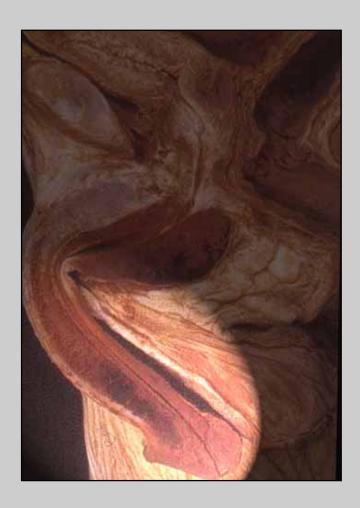

Penile urethra

Two-stage urethroplasty

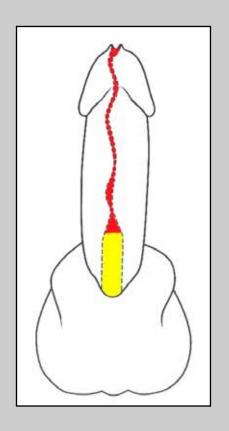

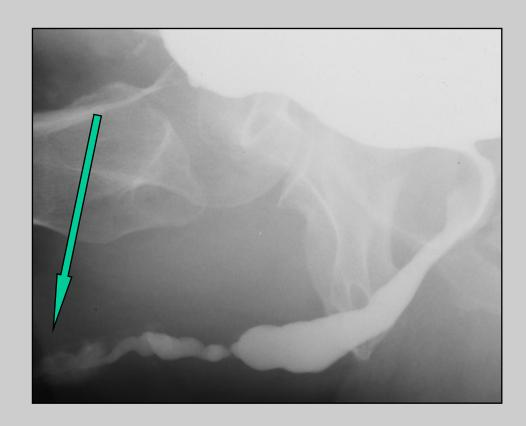

Obliterative penile urethral strictures involving the external urinary meatus

e-mail: info@urethralcenter.it

First stage

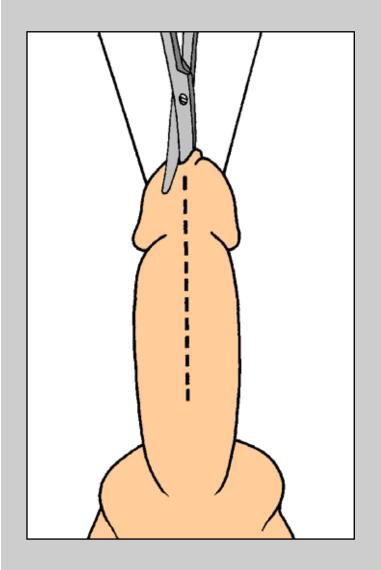

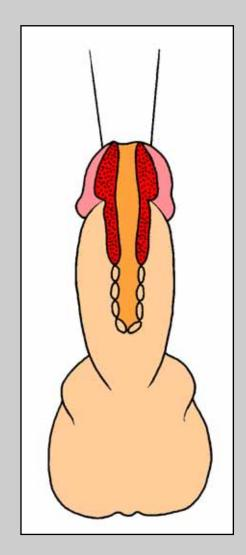

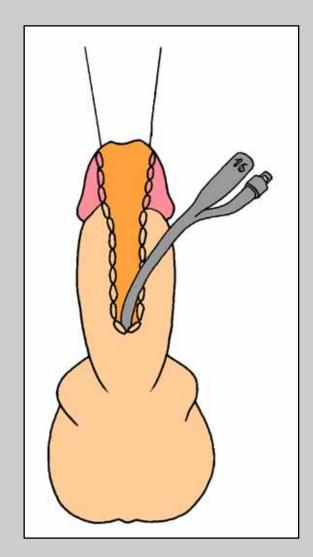

e-mail: info@urethralcenter.it website: www.urethralcenter.it

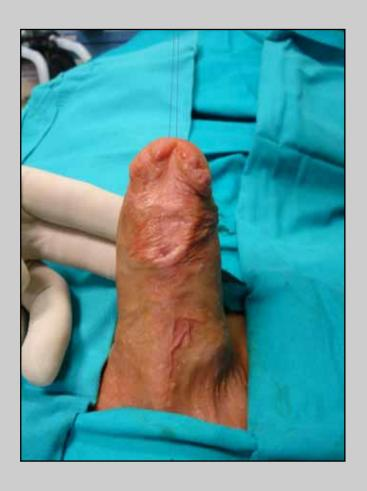

Final appearance of the penile shaft following the first stage

e-mail: info@urethralcenter.it

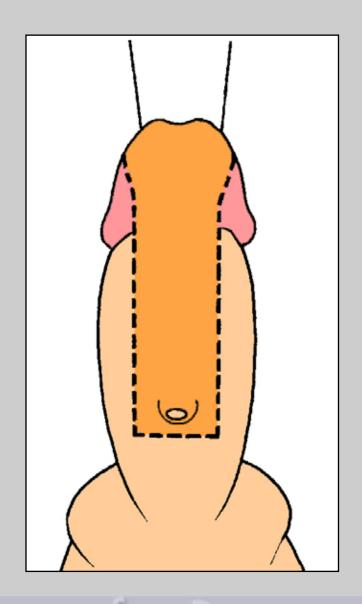

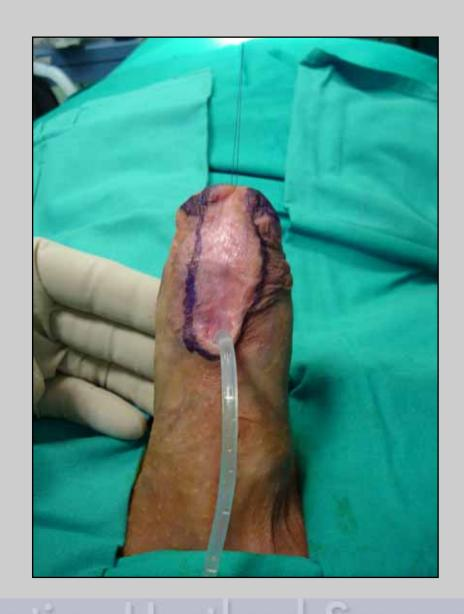

e-mail: info@urethralcenter.it website: www.urethralcenter.it

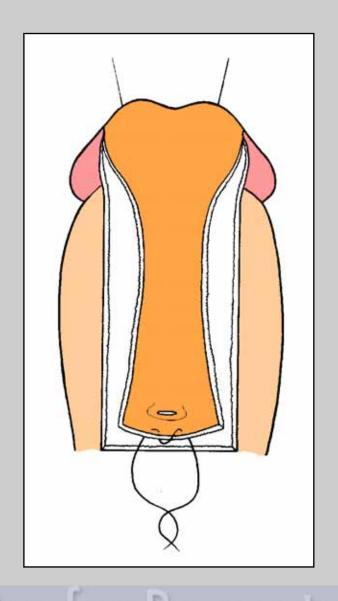

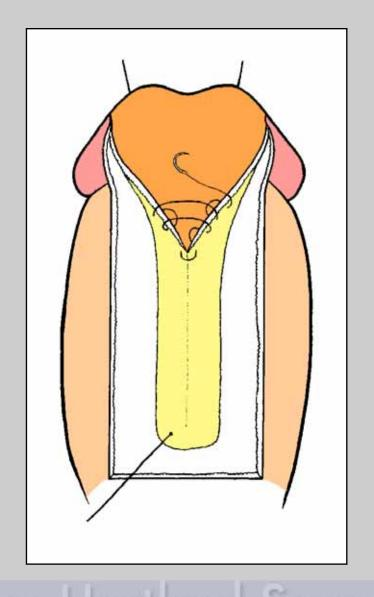

e-mail: info@urethralcenter.it

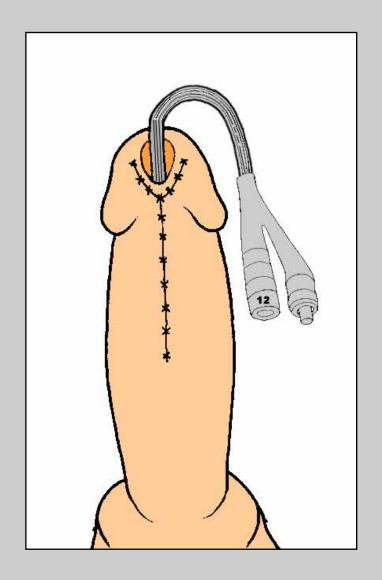

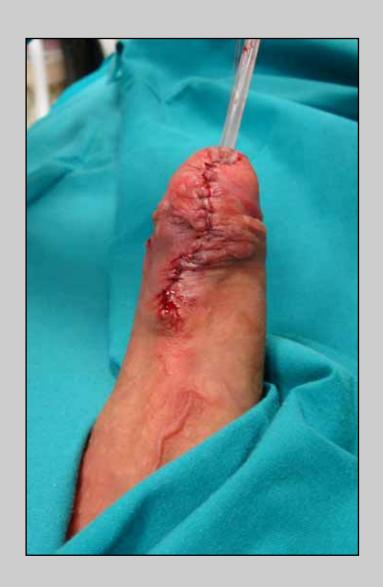

e-mail: info@urethralcenter.it website: www.urethralcenter.it

Post-operative care

> Patient is discharged from the hospital three days after surgery

➤ Patient is maintained on oral antibiotics until the catheter is removed, 10 days following surgery

> Two months following surgery, the patient is evaluated at follow-up visit in outpatient service including uroflowmetry

e-mail: info@urethralcenter.it

Complications following one-stage flap or graft penile urethroplasty









