CENTER FOR RECONSTRUCTIVE URETHRAL SURGERY

GUIDO BARBAGLI, M.D. Arezzo - Italy

e-mail: info@urethralcenter.it

Websites: www.uretra.it www.urethralcenter.it

New classification of anterior urethral strictures and a simplified algorith for their treatment.

e-mail: info@urethralcenter.it Websites:

www.uretra.it es: www.urethralcenter.it

New classification of anterior urethral strictures

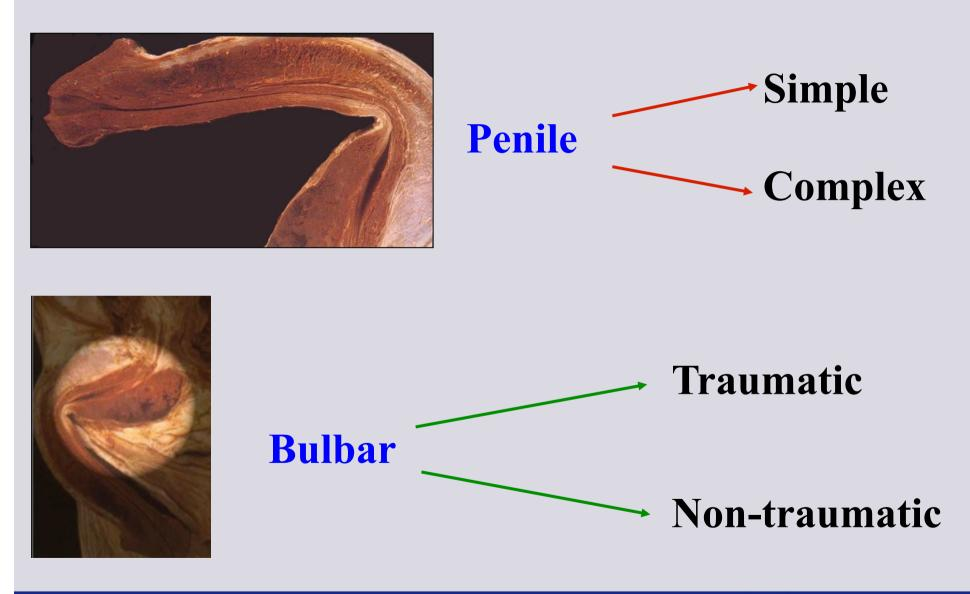

www.uretra.it e-mail: info@urethralcenter.it Websites: www.urethralcenter.it

Simple penile urethral stricture

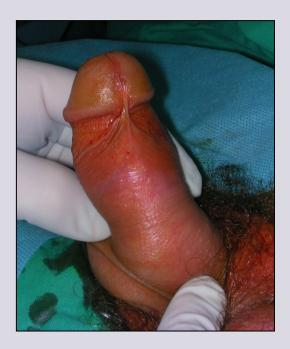

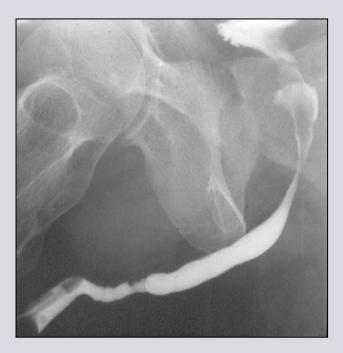

- 1. The penis and genitalia are normal
- 2. Practicable urethral plate
- 3. No Lichen sclerosus
- 4. No failed hypospadis repair
- 5. No prior failed urethroplasty

Complex penile urethral stricture

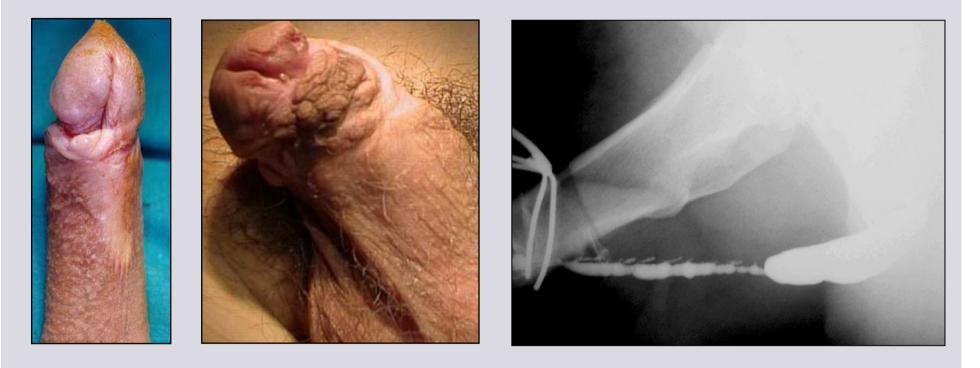

- 1. Genital Lichen sclerosus
- 2. Failed hypospadias repair
- 3. Prior failed urethroplasty
- 4. No practicable urethral plate

www.uretra.it e-mail: info@urethralcenter.it Websites: www.urethralcenter.it

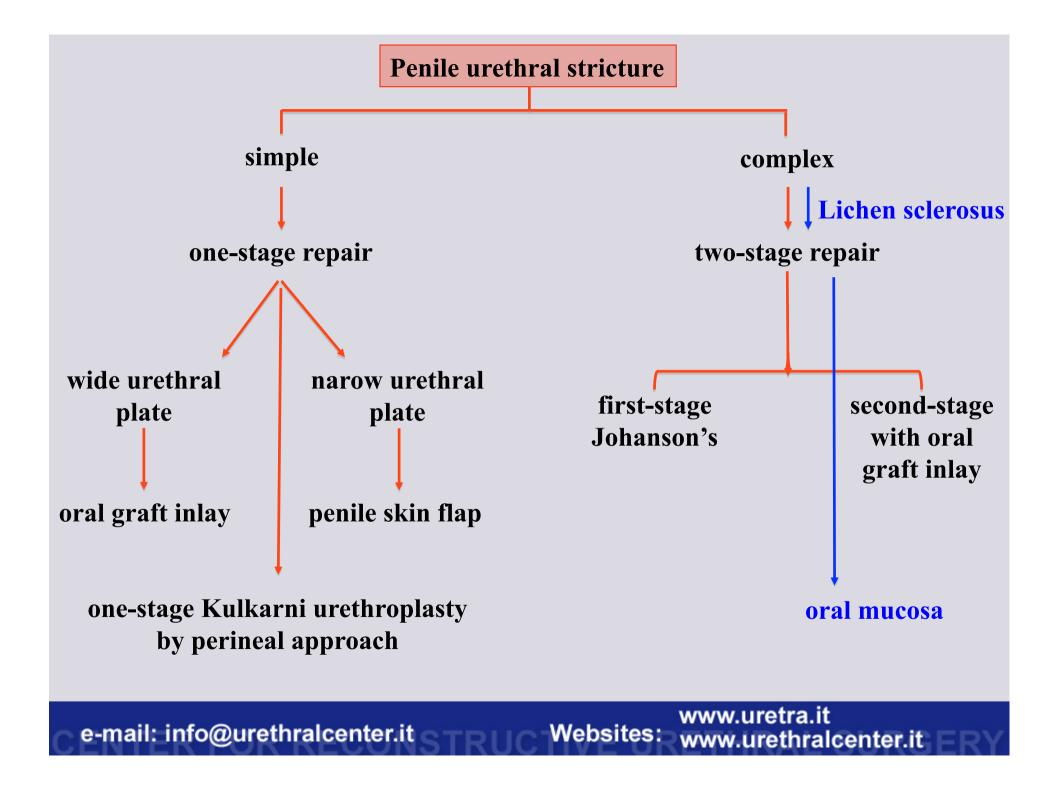

One-stage penile graft urethroplasty (wide urethral plate)

Surgical technique

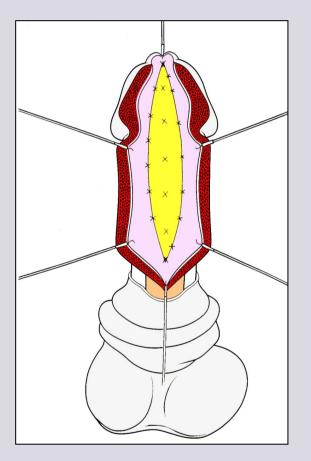

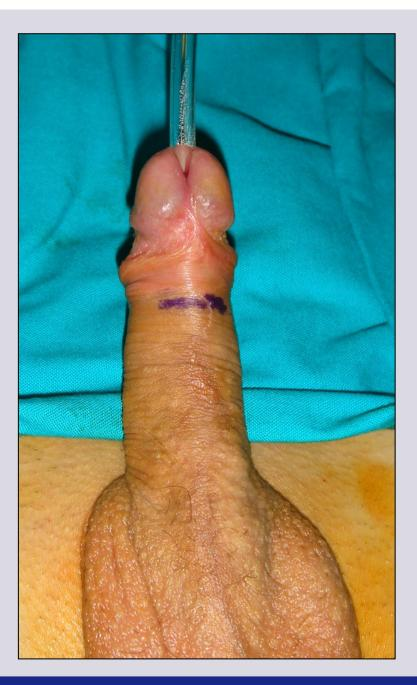

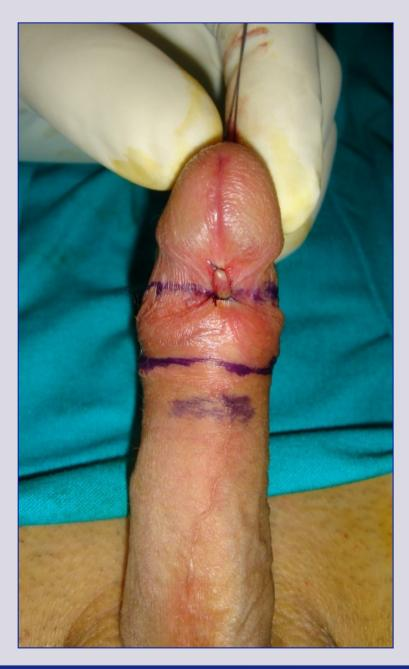

e-mail: info@urethralcenter.it Websites

www.uretra.it Websites: www.urethralcenter.it

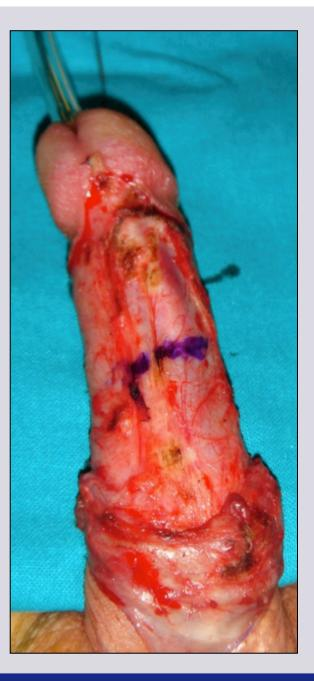

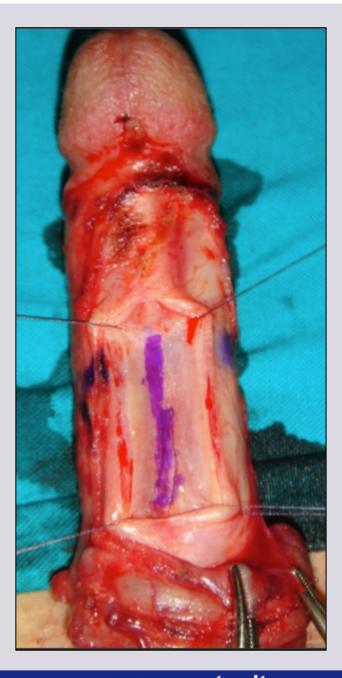

www.uretra.it e-mail: info@urethralcenter.it Websites: www.urethralcenter.it ERV

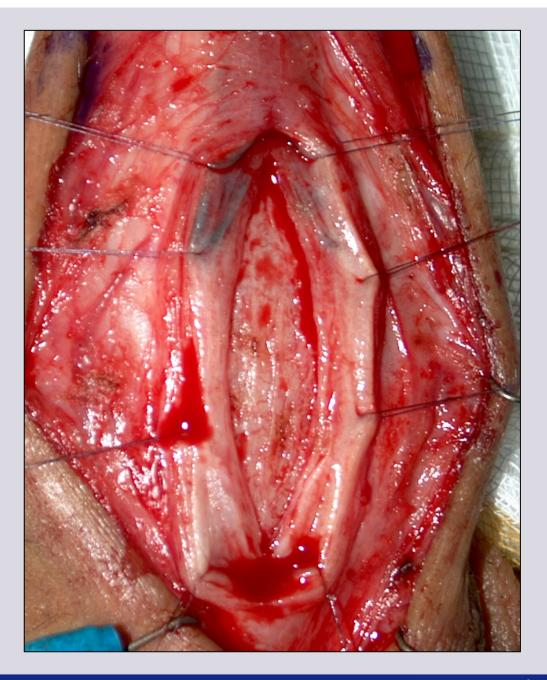

www.uretra.it e-mail: info@urethralcenter.it Websites: www.urethralcenter.it

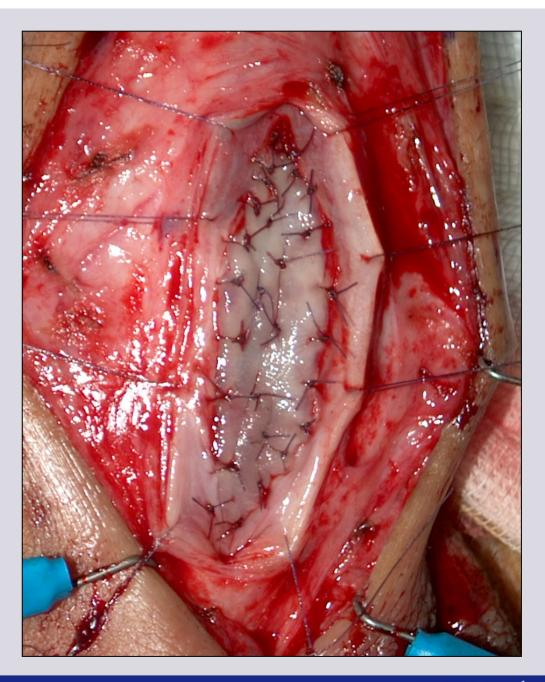

e-mail: info@urethralcenter.it _____Websites: www.uretra.it www.urethralcenter.it _____

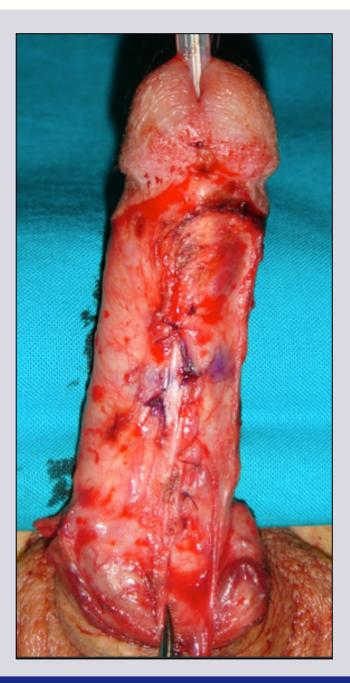

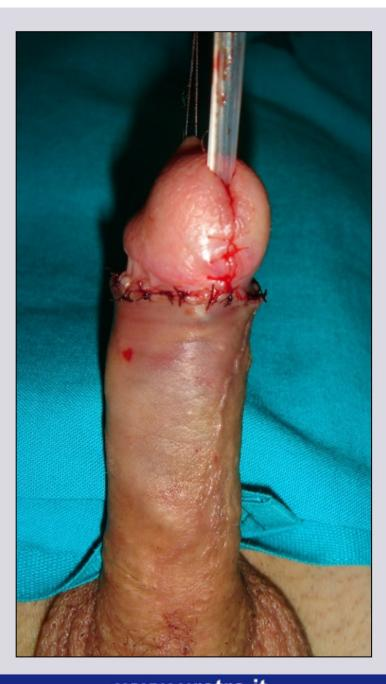

www.uretra.it e-mail: info@urethralcenter.it Websites: www.urethralcenter.it E R

One-stage penile flap urethroplasty (narrow urethral plate)

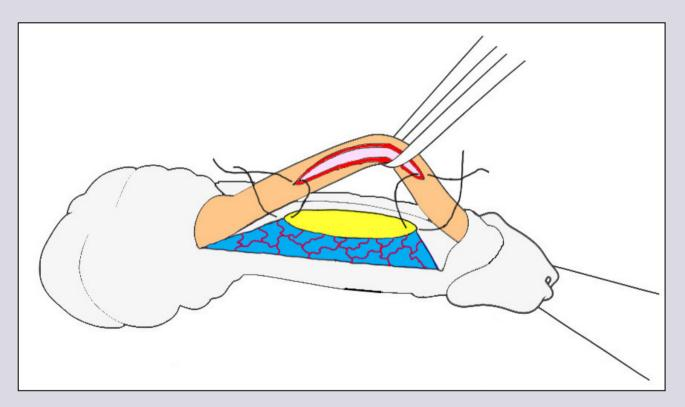

Surgical technique

www.uretra.it e-mail: info@urethralcenter.it Websites: www.urethralcenter.it

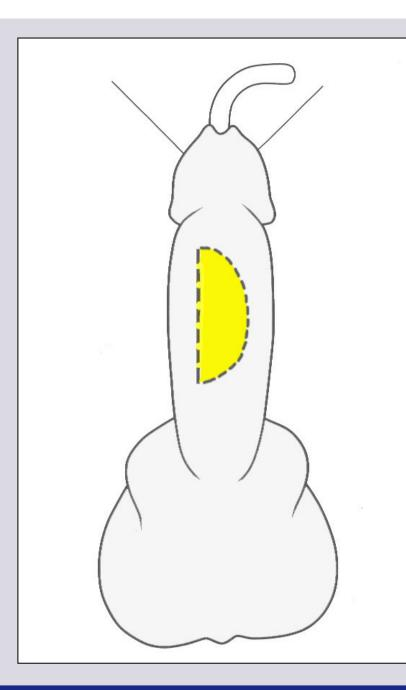

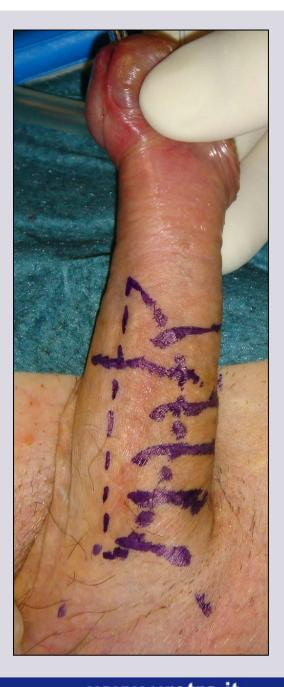

e-mail: info@urethralcenter.it Websites: www.uretra.it Websites: www.urethralcenter.it

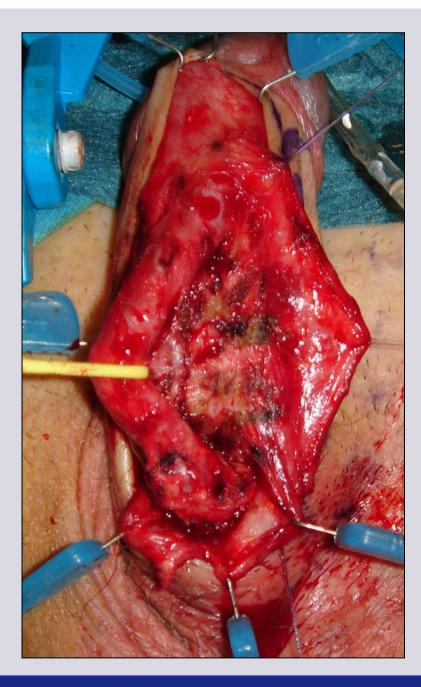

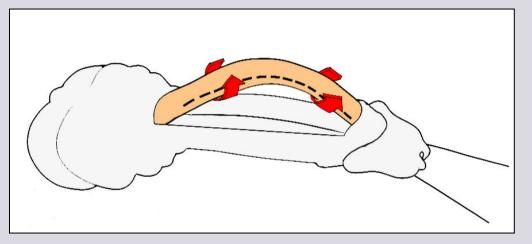

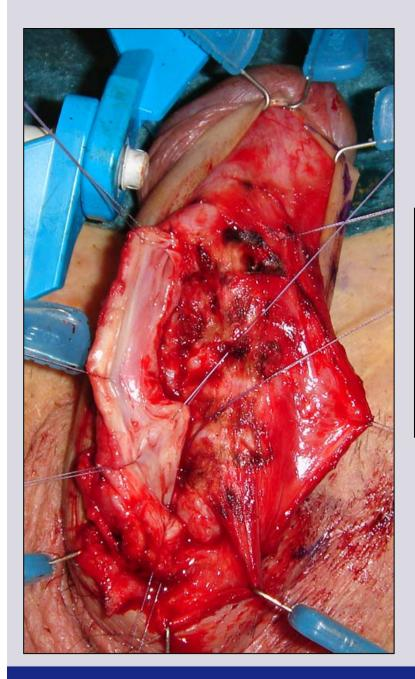

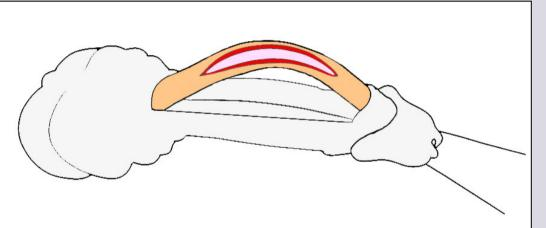

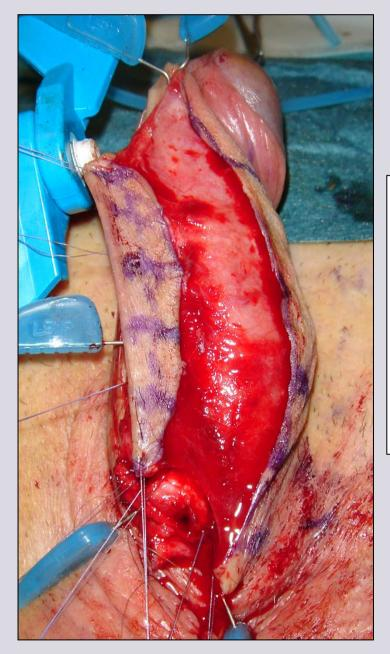

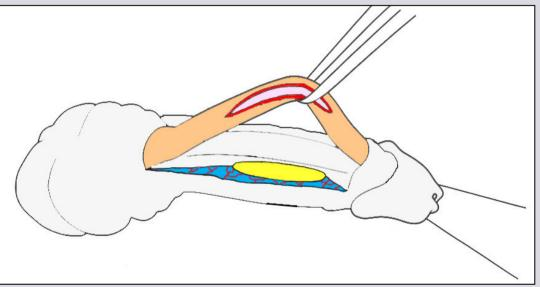

FR

e-mail: info@urethralcenter.it Websites: www.uretra.it www.urethralcenter.it

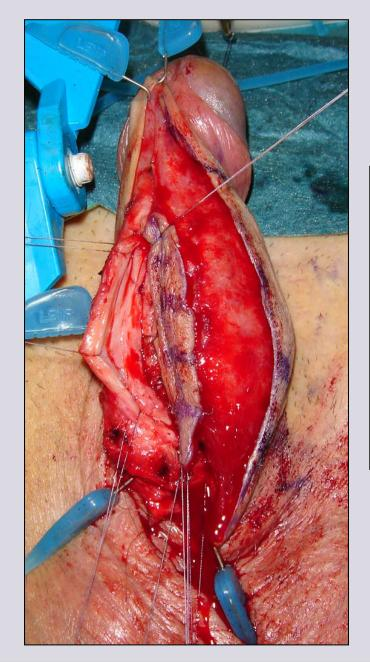

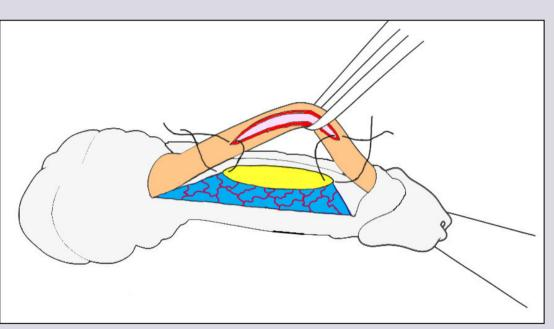

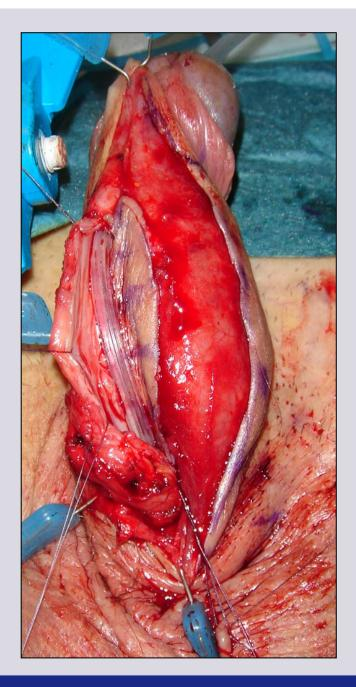

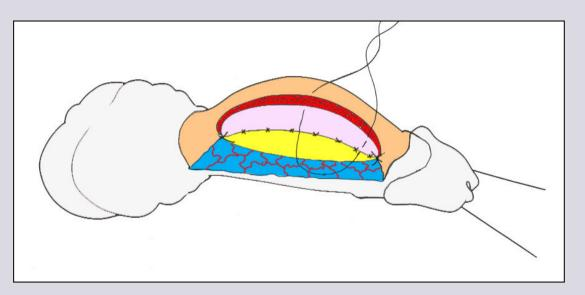

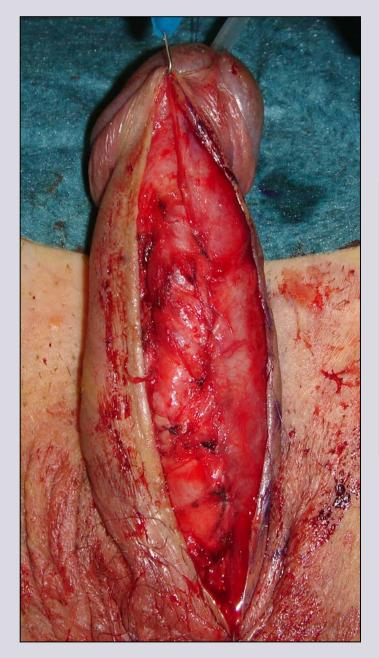

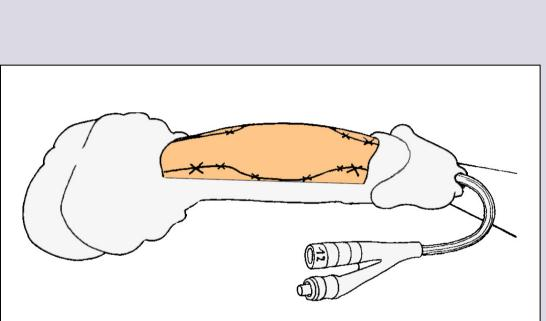

e-mail: info@urethralcenter.it Websites: www.uretra.it www.urethralcenter.it

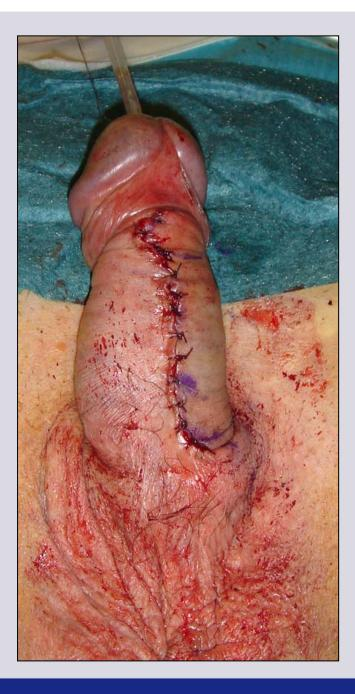

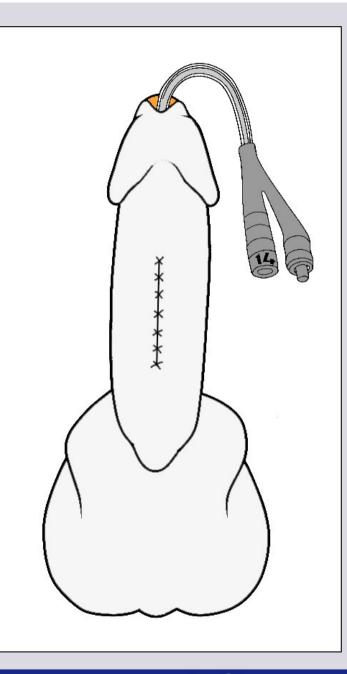

e-mail: info@urethralcenter.it

www.uretra.it Websites: www.urethralcenter.it **One-stage penile urethroplasty:** graft or flap ?

* NO sure data available from literature

NO comparative studies including evaluation of post-operative sexual and aesthetic dysfuctions and patient satisfaction

Surgeon background and preference



e-mail: info@urethralcenter.it

www.uretra.it Websites: www.urethralcenter.it

One-stage Kulkarni urethroplasty by perineal approach

Surgical technique

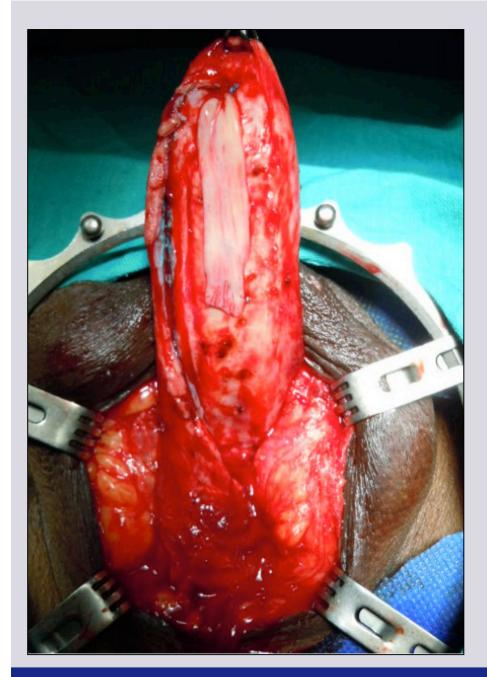

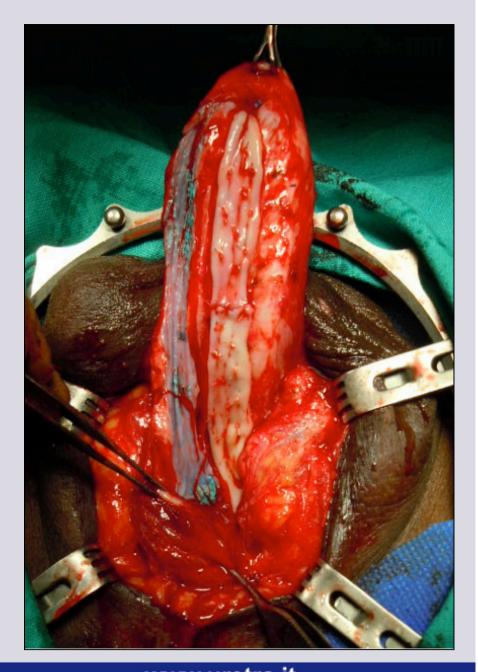

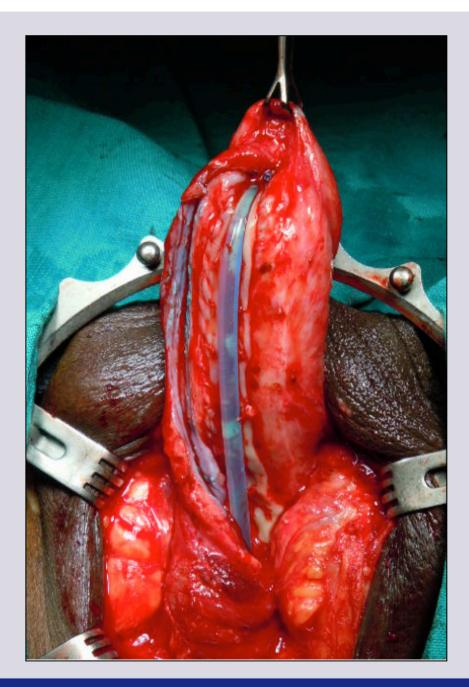

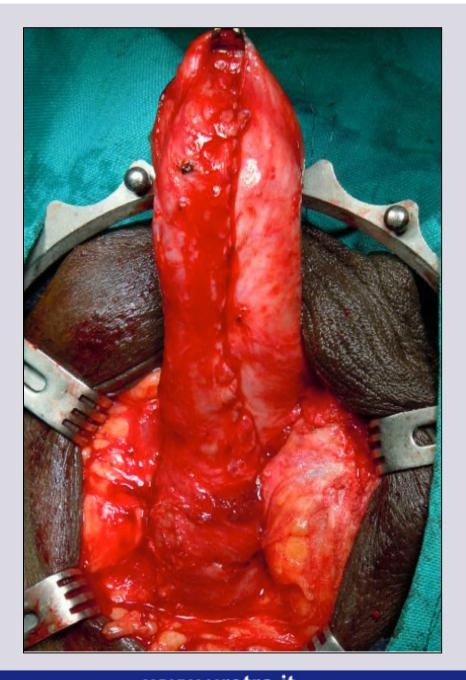

e-mail: info@urethralcenter.it _____Websites: www.uretra.it www.urethralcenter.it _____

Surgical repair of complex penile urethral stricture

Staged repair

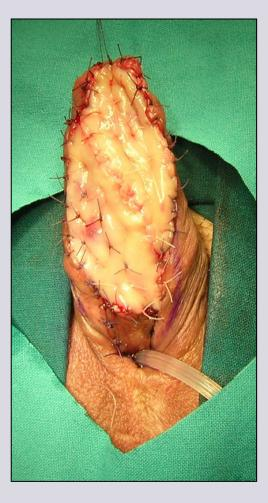

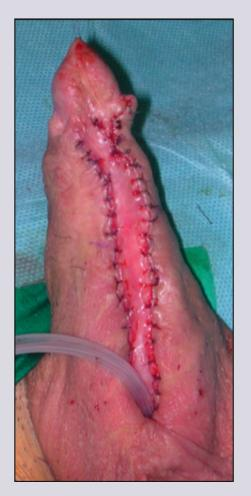

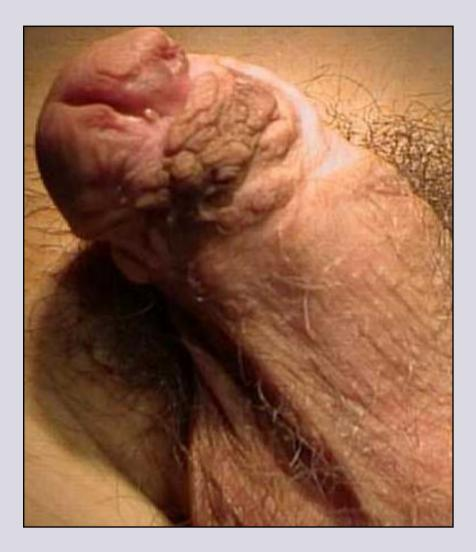

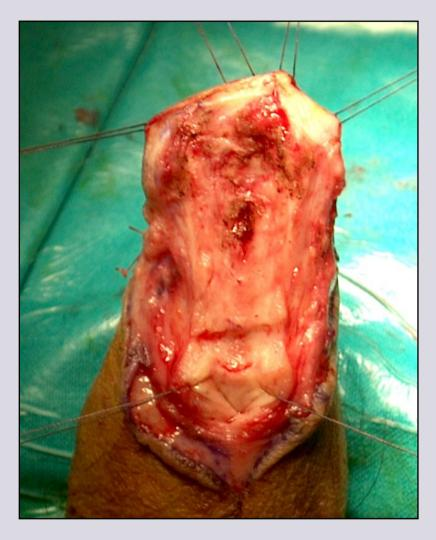

www.uretra.it e-mail: info@urethralcenter.it Websites: www.urethralcenter.it ER

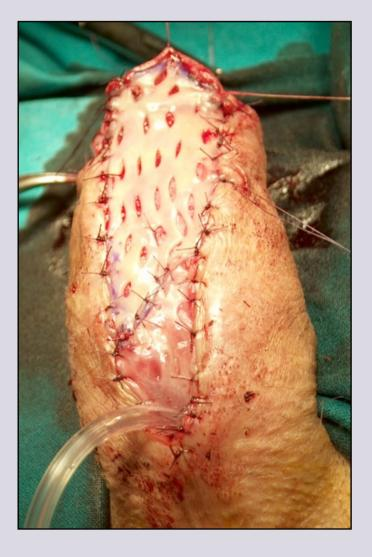

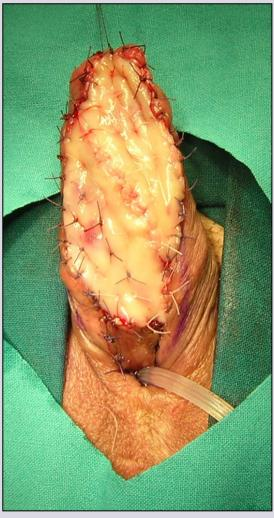

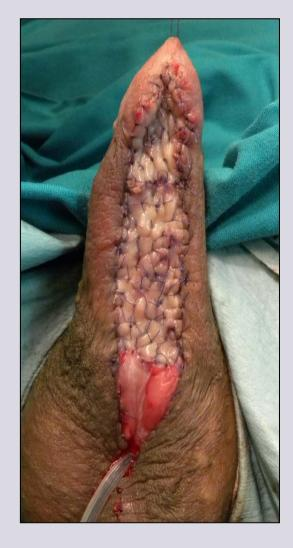

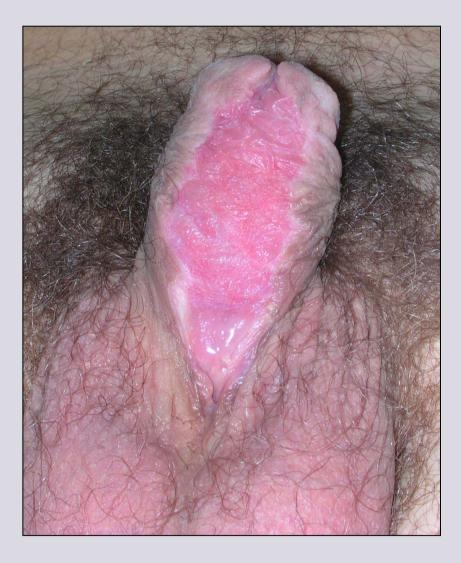

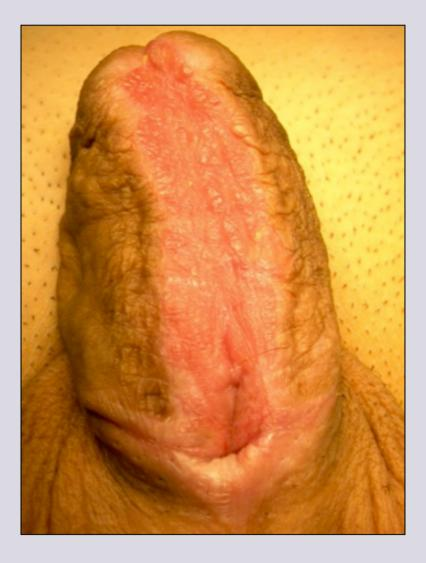

www.uretra.it e-mail: info@urethralcenter.it Websites: www.urethralcenter.it ER

Second stage

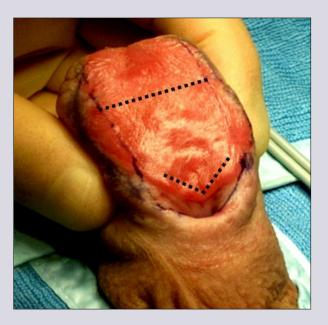

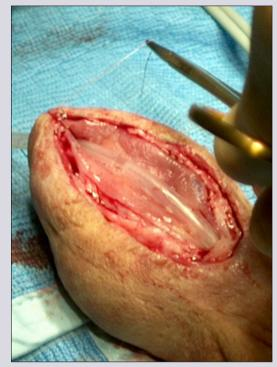

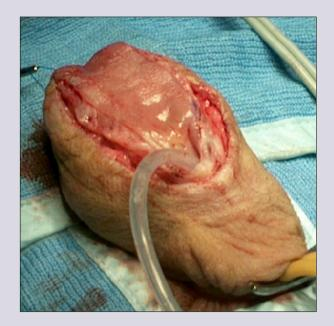

e-mail: info@urethralcenter.it _____ Web

www.uretra.it Websites: www.urethralcenter.it

Second stage

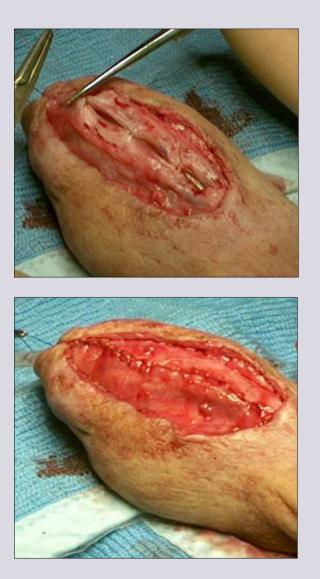

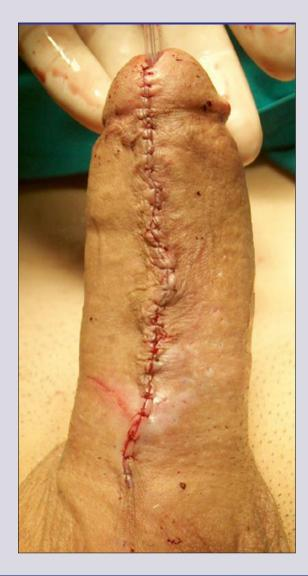

39% of patients require new surgical revision of the grafted area

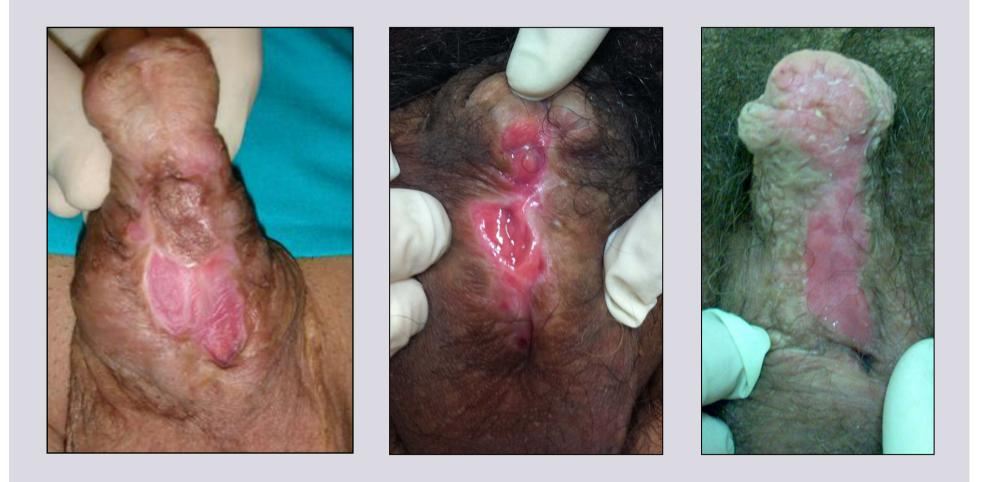

Eur Urol 2006; 49: 887-895

e-mail: info@urethralcenter.it

Websites: www.uretra.it www.urethralcenter.it

First stage – Johanson's urethroplasty

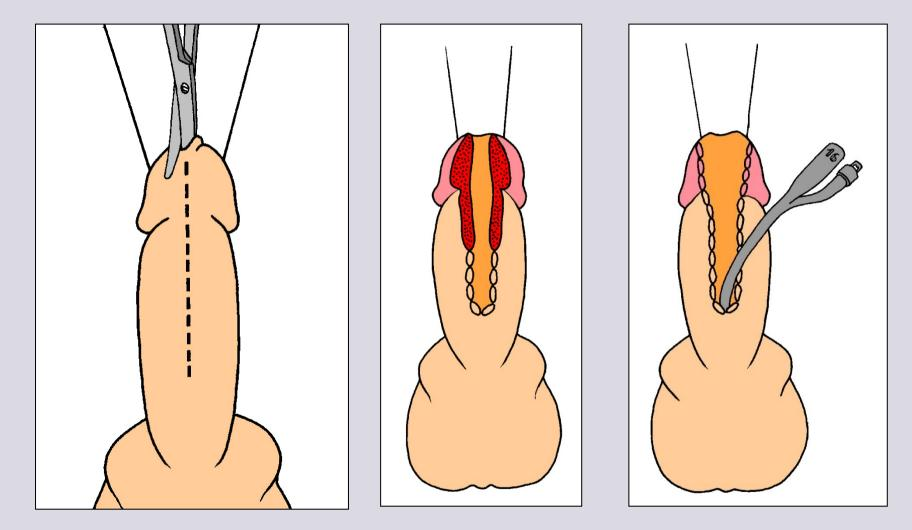

First stage – Johanson's urethroplasty

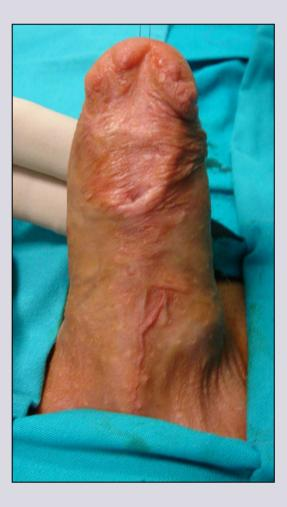

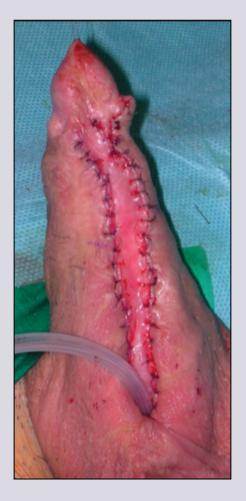

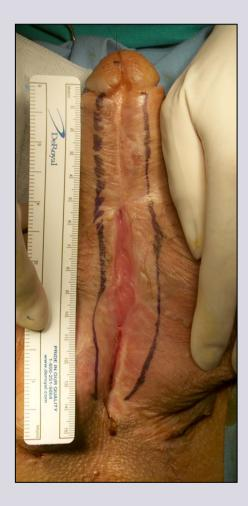

Second stage – Oral graft inlay urethroplasty

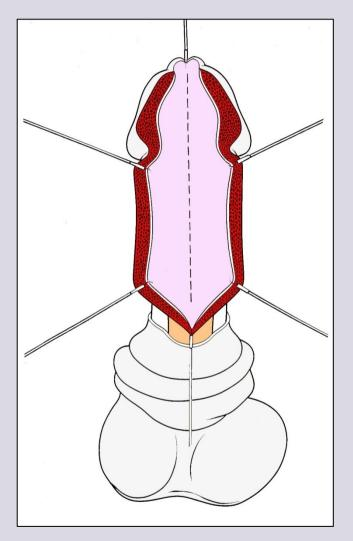

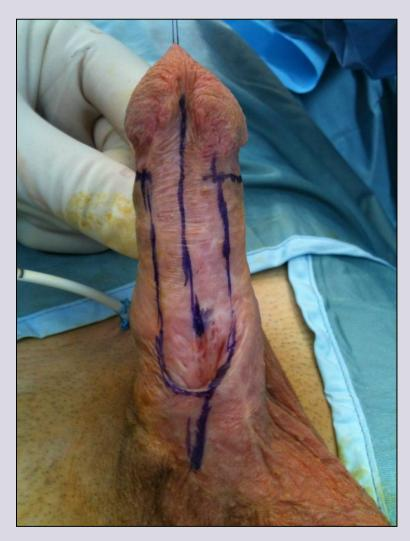

www.uretra.it e-mail: info@urethralcenter.it Websites: www.urethralcenter.it ERV

Second stage – Oral graft inlay urethroplasty

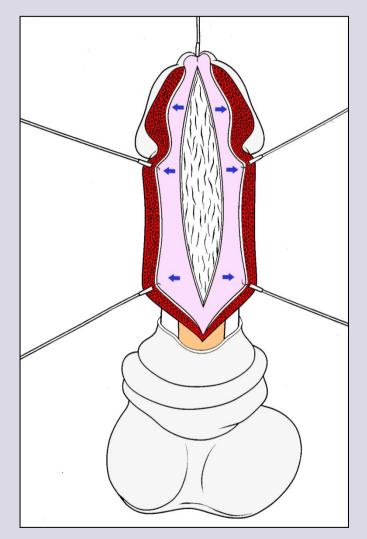

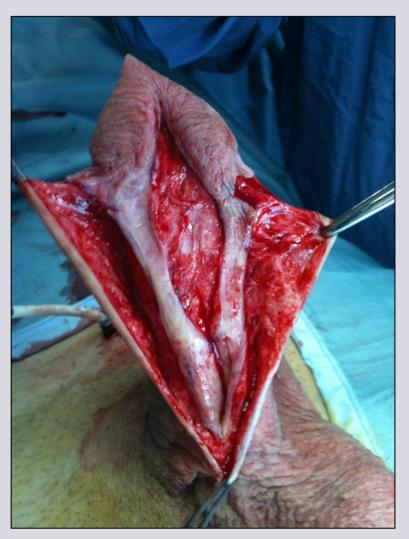

www.uretra.it e-mail: info@urethralcenter.it Websites: www.urethralcenter.it ERV

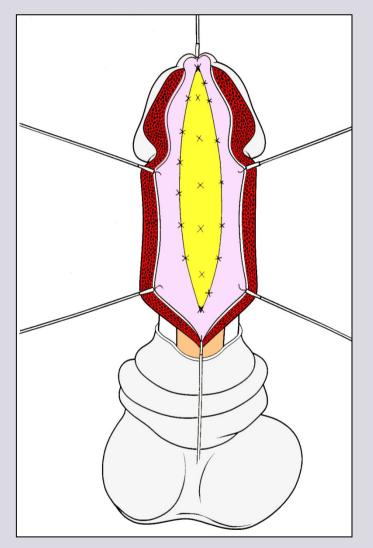

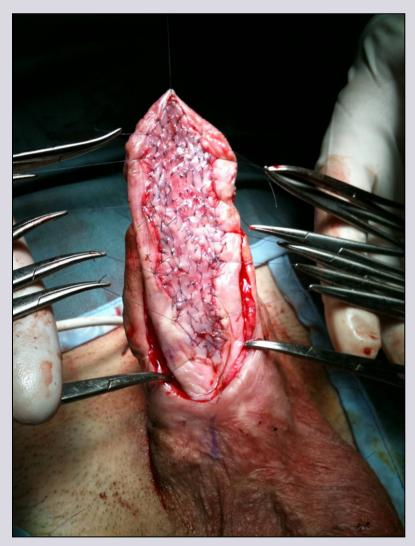

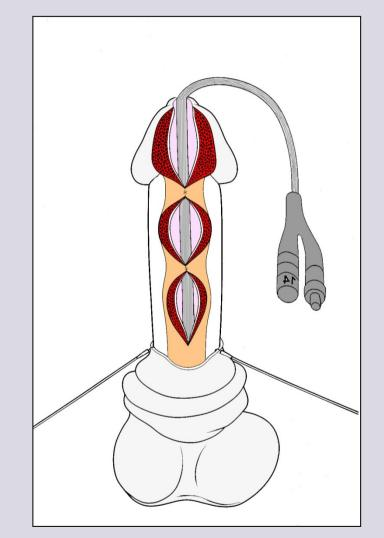

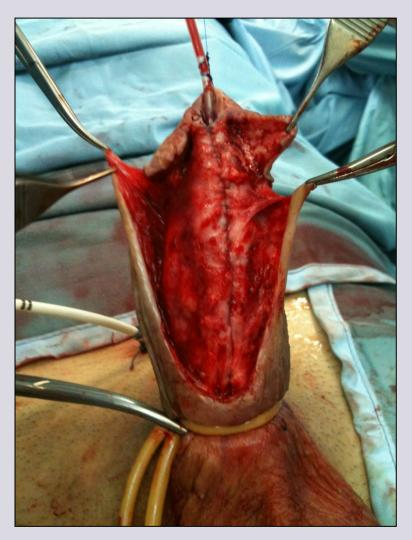

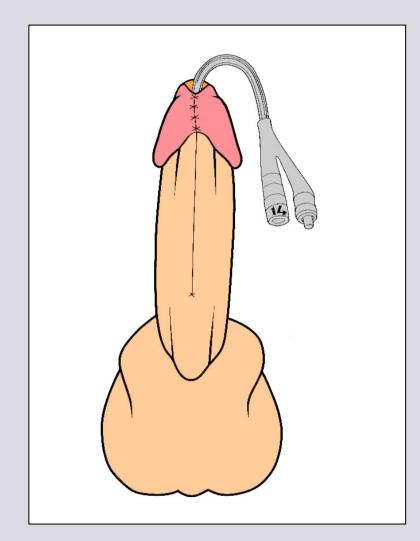

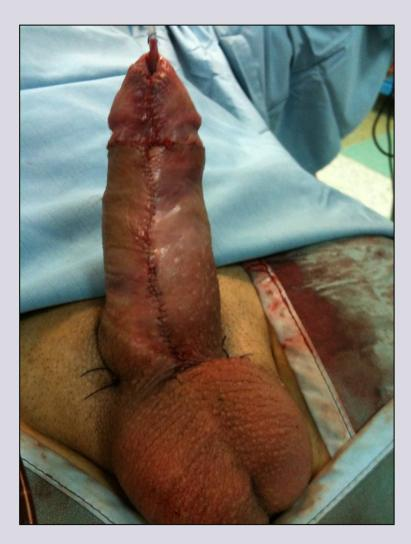

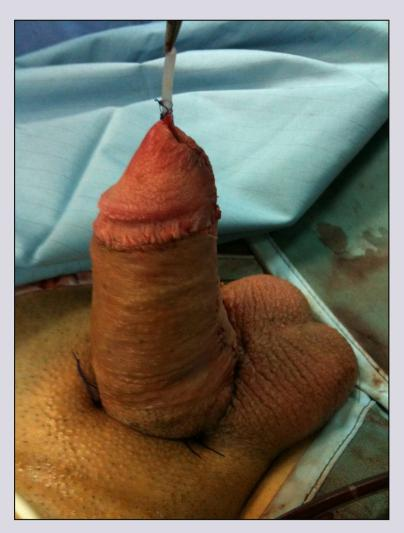

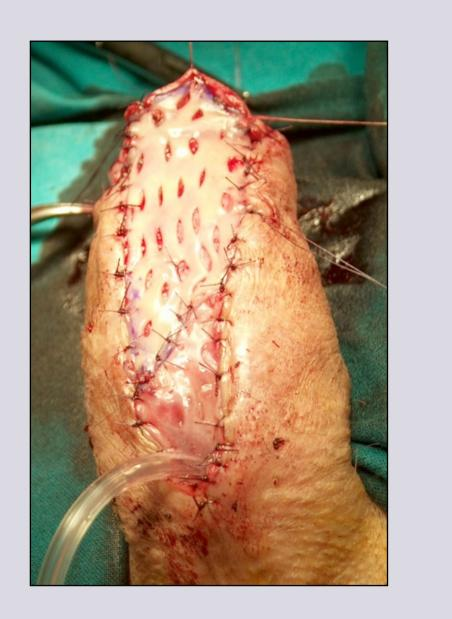



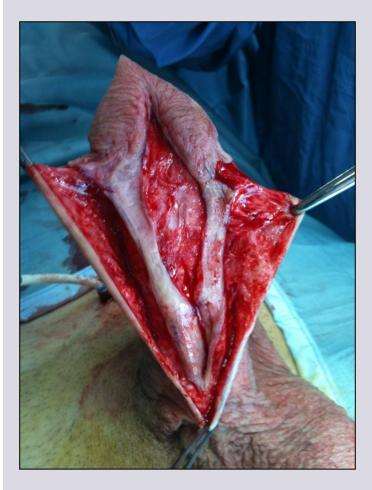

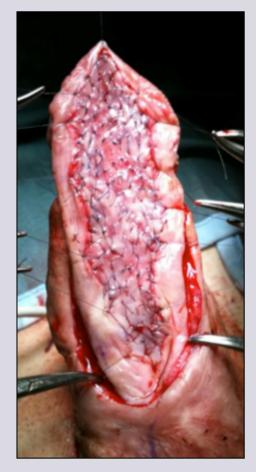

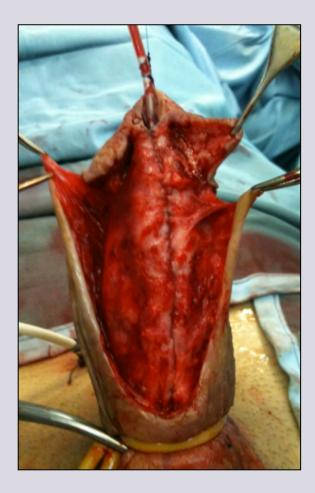

e-mail: info@urethralcenter.it Websites: www.uretra.it

New classification of anterior urethral strictures

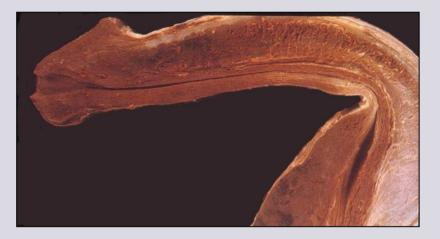



Penile

Complex

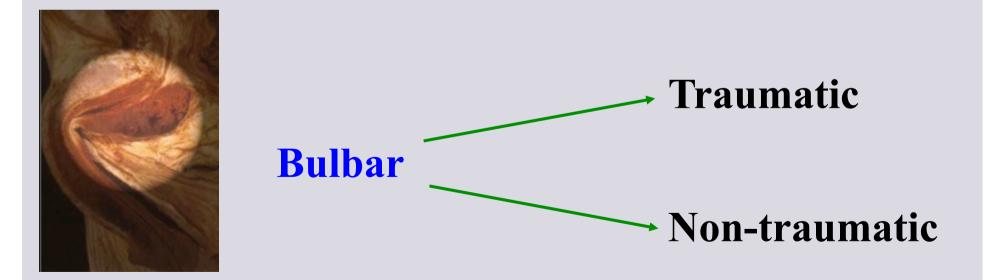

Etiology of bulbar urethral stricture

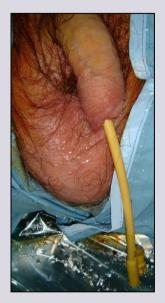

Catheter

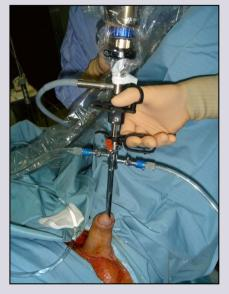

Instrumentation

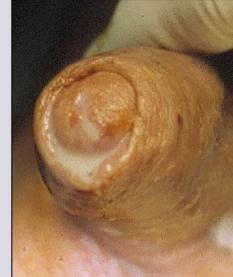

Infection

Idiopathic Radiotherapy Other



Trauma

e-mail: info@urethralcenter.it Websites:

www.uretra.it

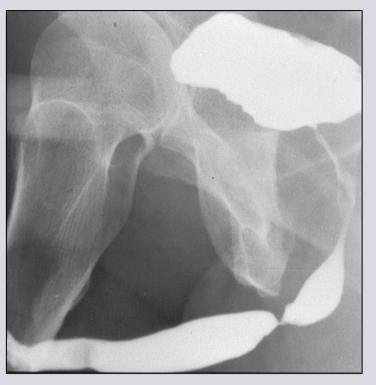

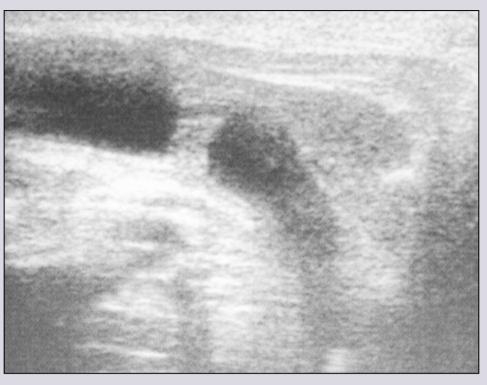

- 1. Obliterative stricture
- 2. No practicable urethral plate
- 3. Scar tissue
- 4. Short or long fibrous gap

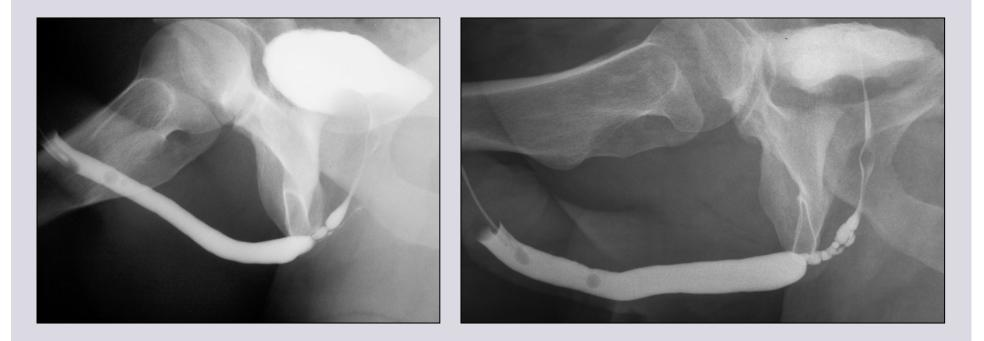

- 1. Etiology: idiopathic catheter instrumentation infection other
- 2. Practicable urethral plate (3 Fr. Sensor guidewire)
- 3. No fibrous gap

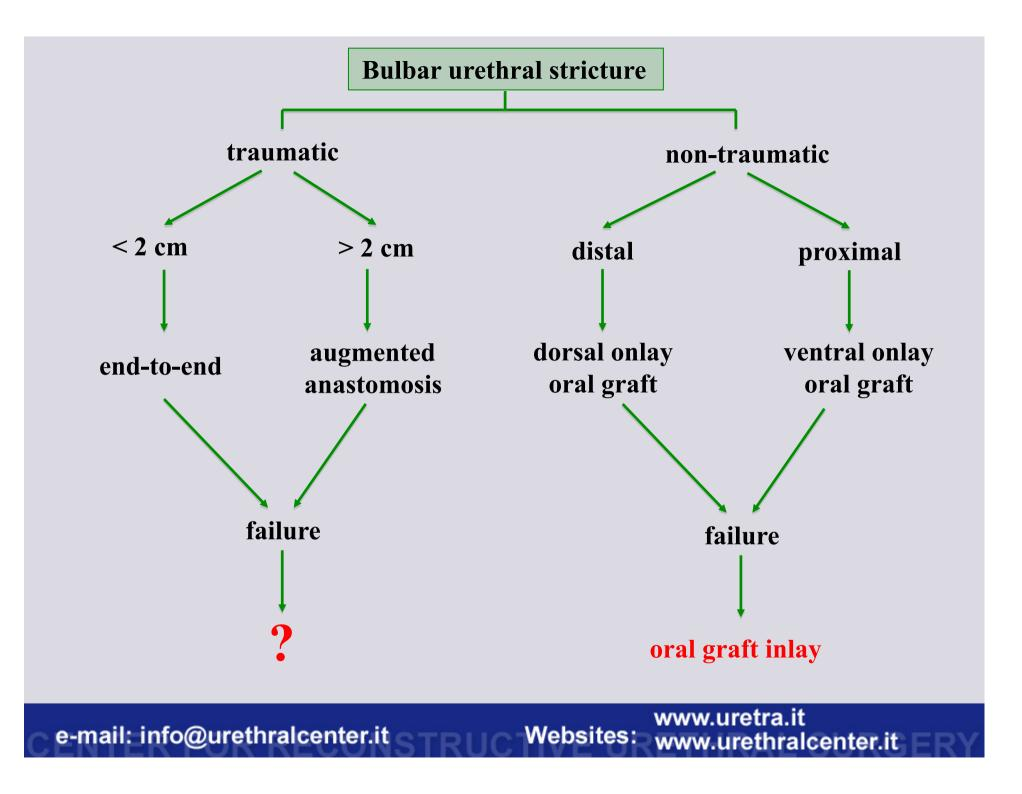

Reconstruction of the bulbar urethra in traumatic stricture

e-mail: info@urethralcenter.it Websites:

www.uretra.it

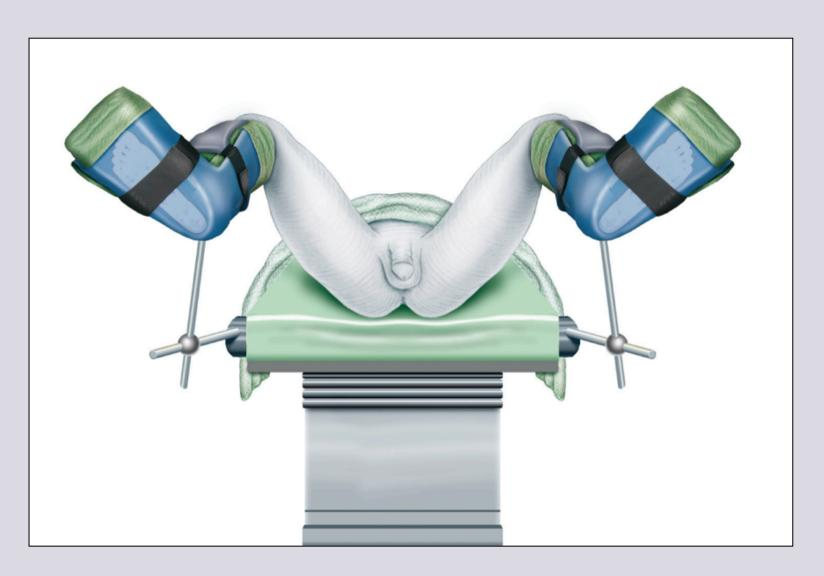

Simple lithotomy position

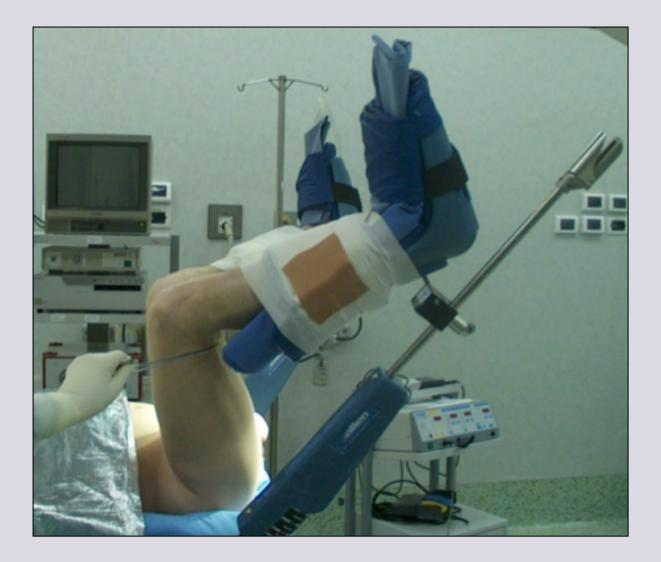

Allen stirrups

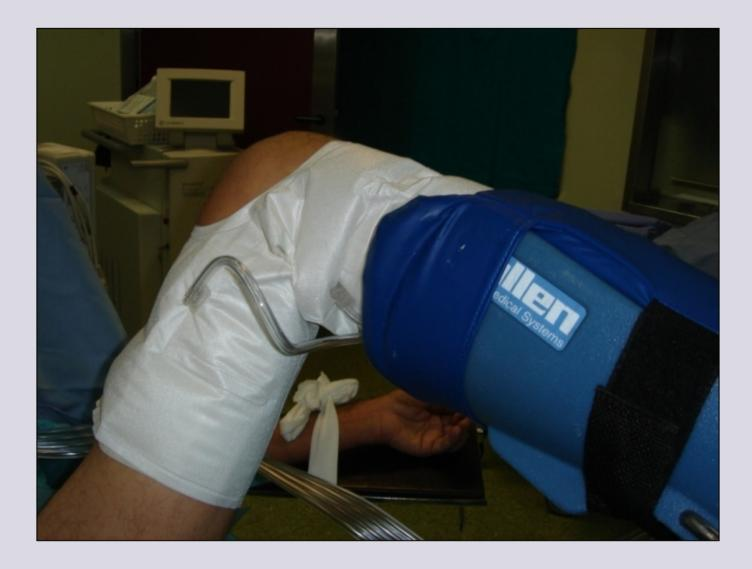

Sequential inflatable compression sleeves

1 - 2 cm traumatic bulbar urethral stricture

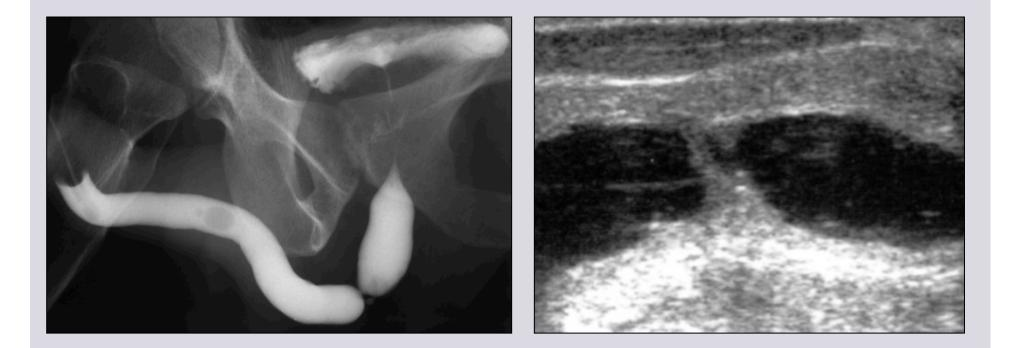

e-mail: info@urethralcenter.it Websites: www.uretra.it

End-to-end anastomosis

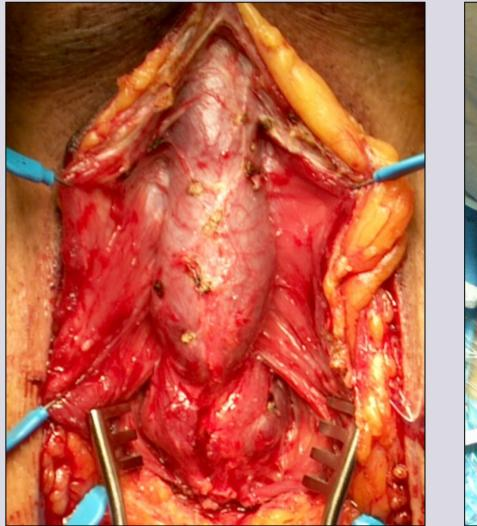

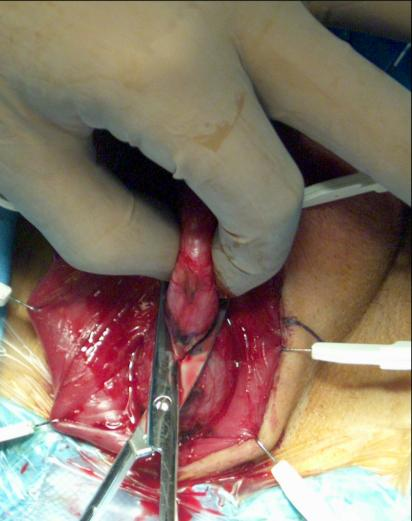

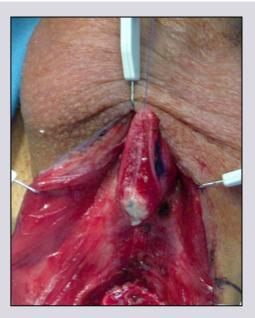

distal end

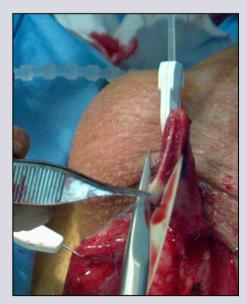

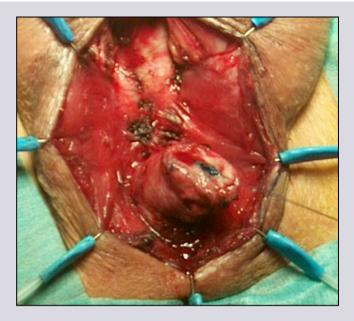

proximal end

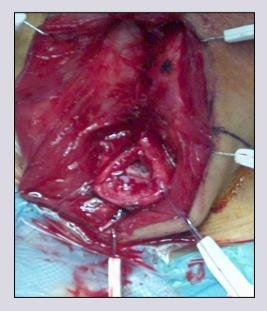

e-mail: info@urethralcenter.it Websites: www.uretra.it

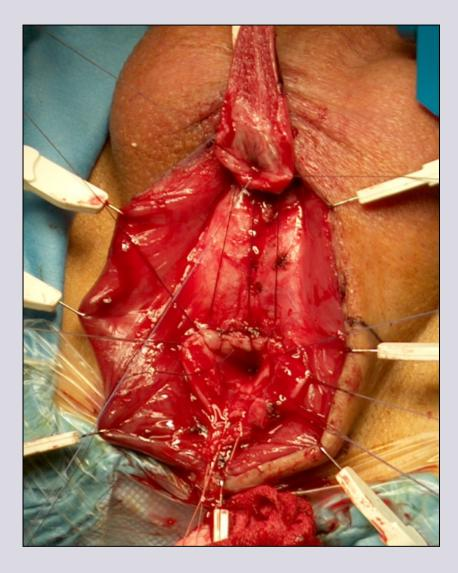

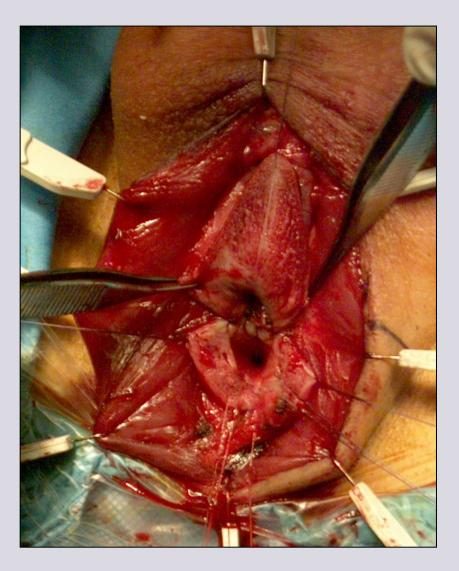

e-mail: info@urethralcenter.it Websites: www.uretra.it

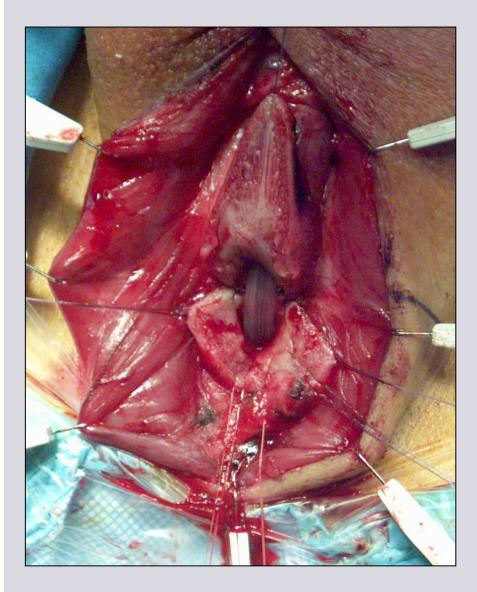

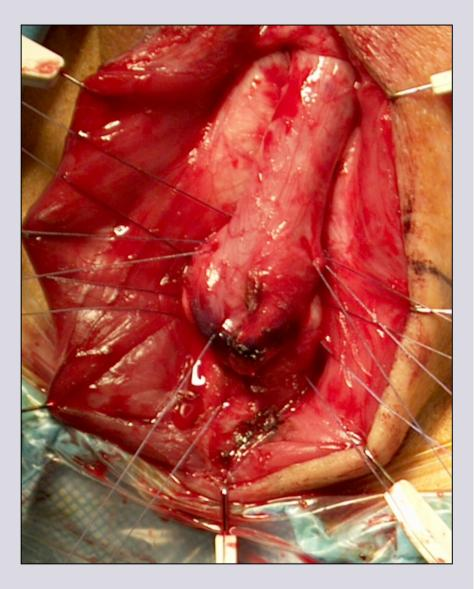

2 - 4 cm traumatic bulbar urethral stricture

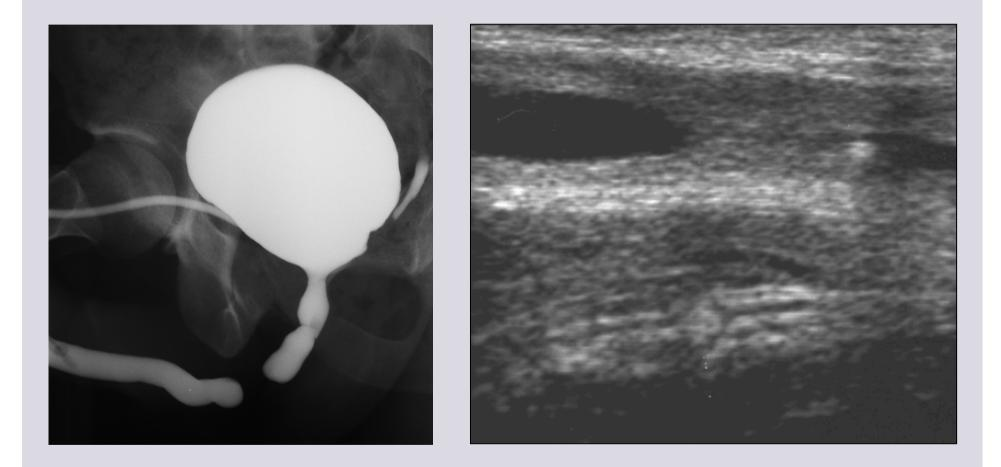

Augmented anastomotic repair

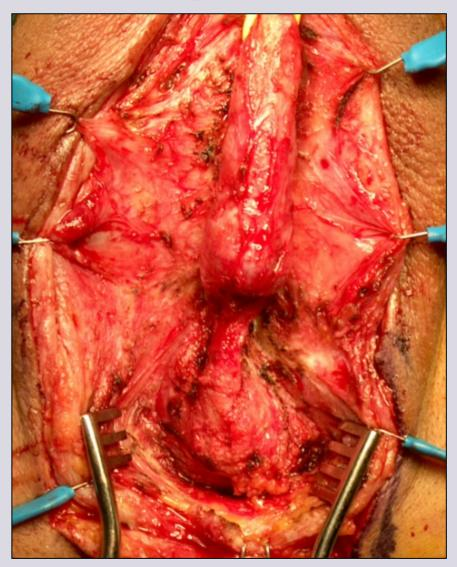

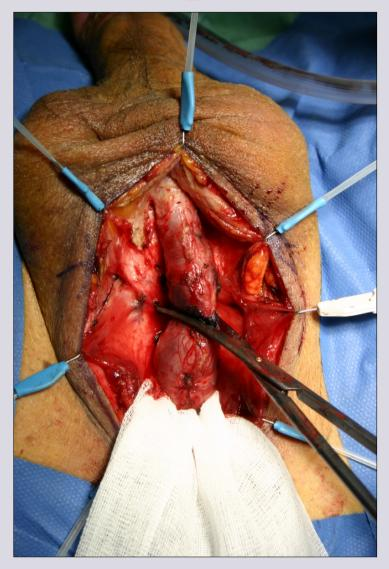

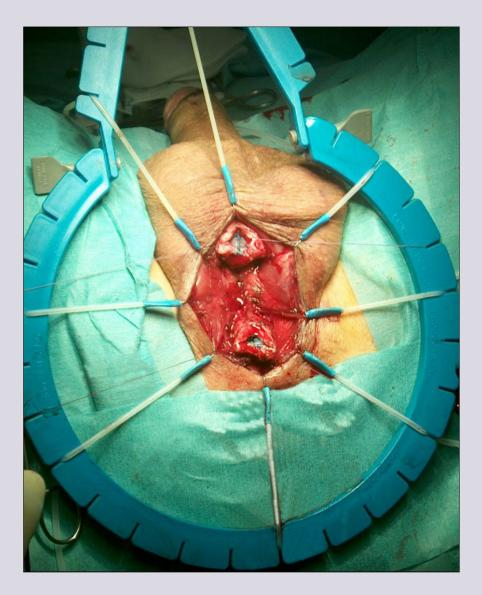

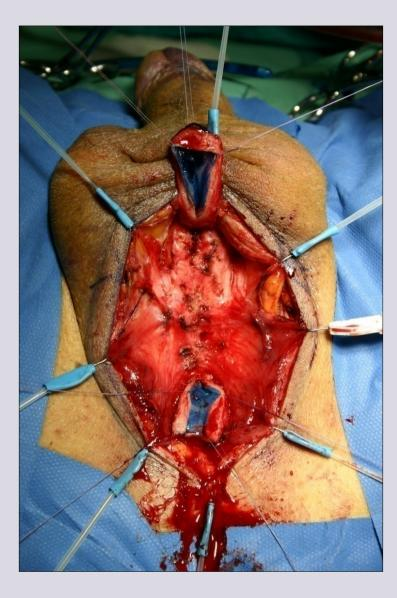

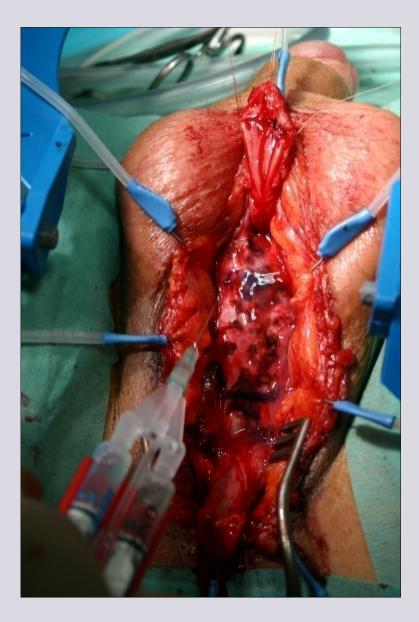

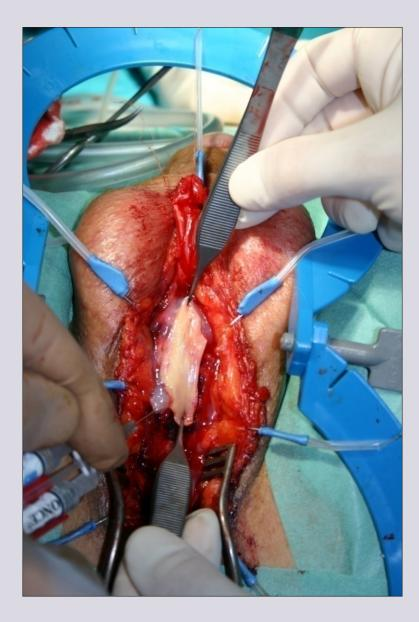

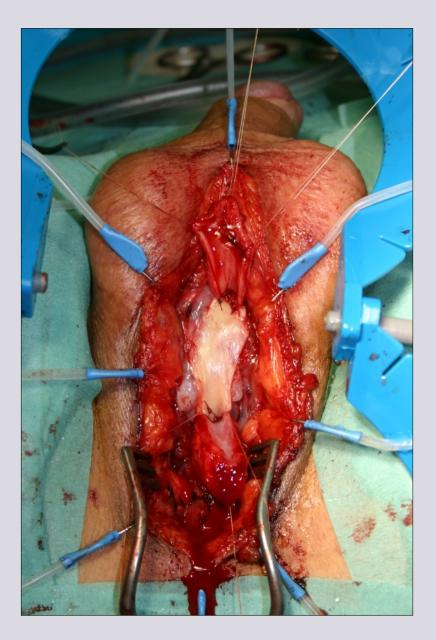

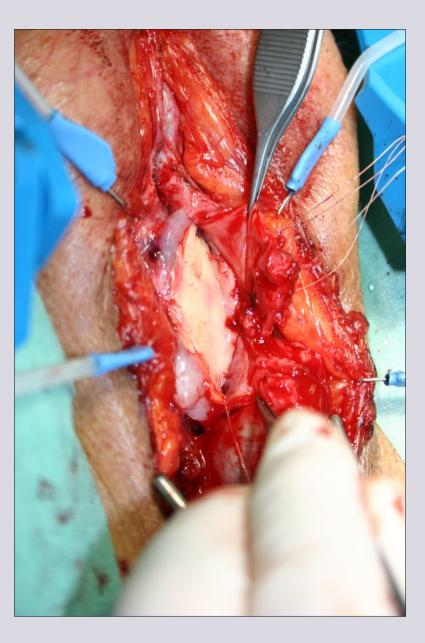

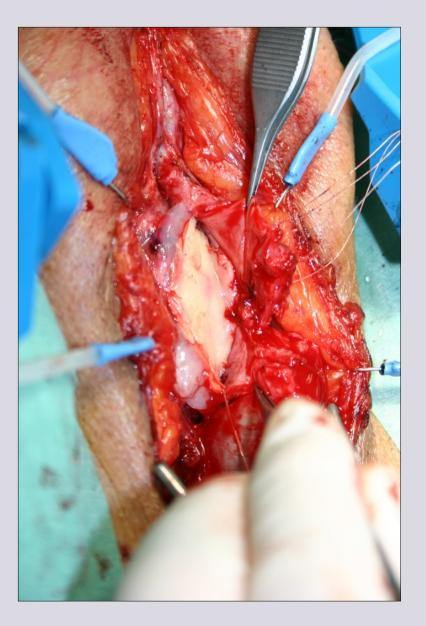

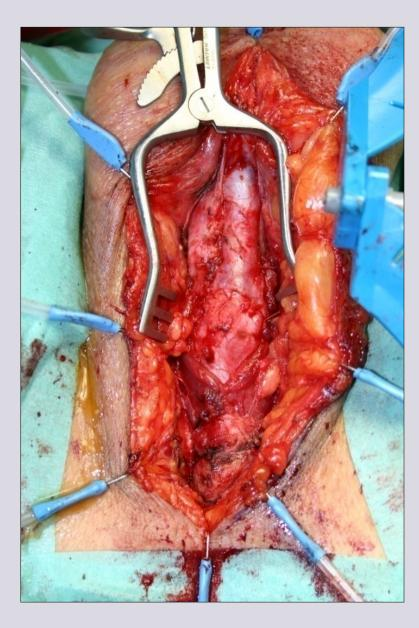

e-mail: info@urethralcenter.it Websites: www.uretra.it

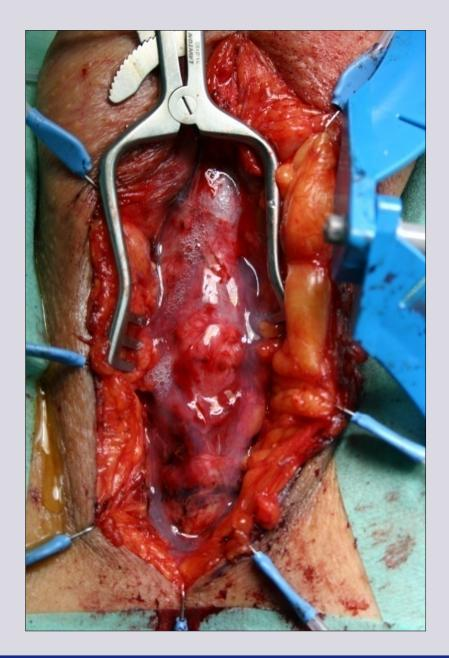

Reconstruction of the bulbar urethra in non-traumatic stricture

e-mail: info@urethralcenter.it Websites:

www.uretra.it es: www.urethralcenter.it

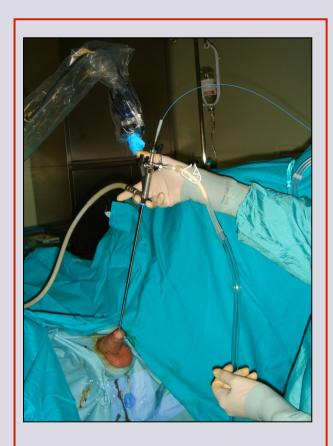

Pre-operative urethroscopy

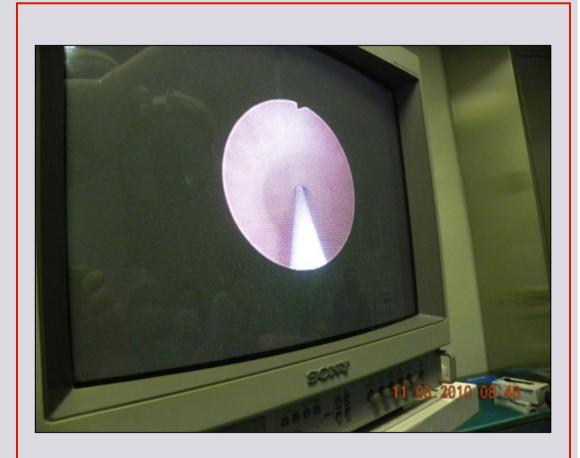

Insert Sensor 3 Fr. guidewire

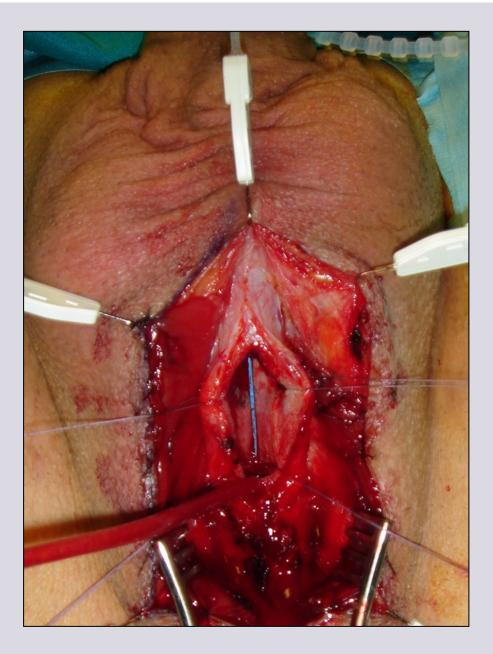

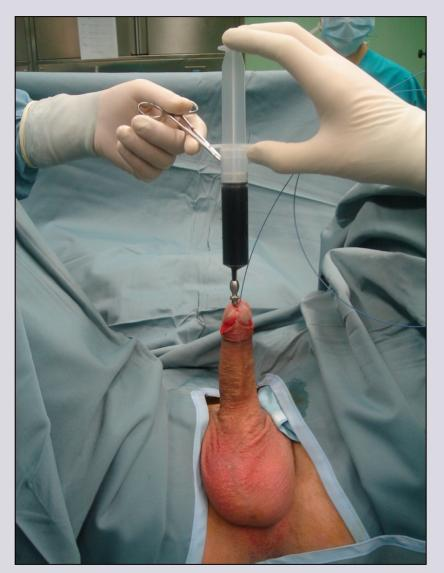

Inject methylene blue inside the urethra (G. Webster)

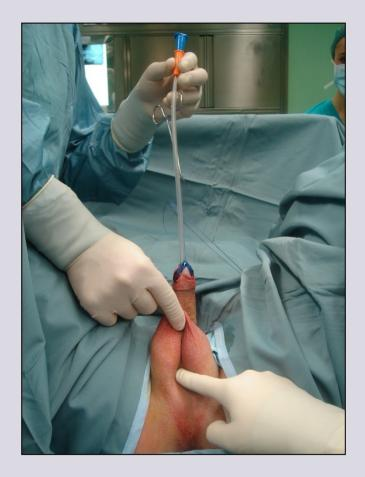

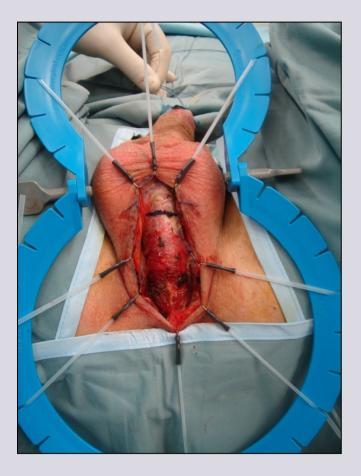

Calibrate the distal urethra and identify the distal stop

e-mail: info@urethralcenter.it Websites: www.uretra.it

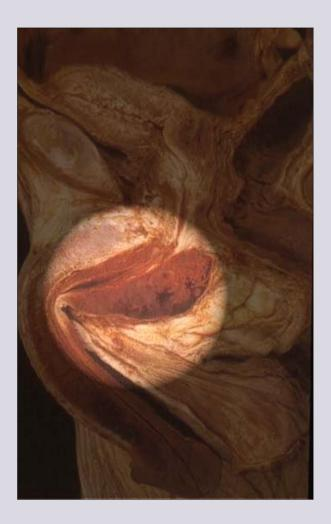

Ventral or dorsal graft?

Ventral or dorsal graft?

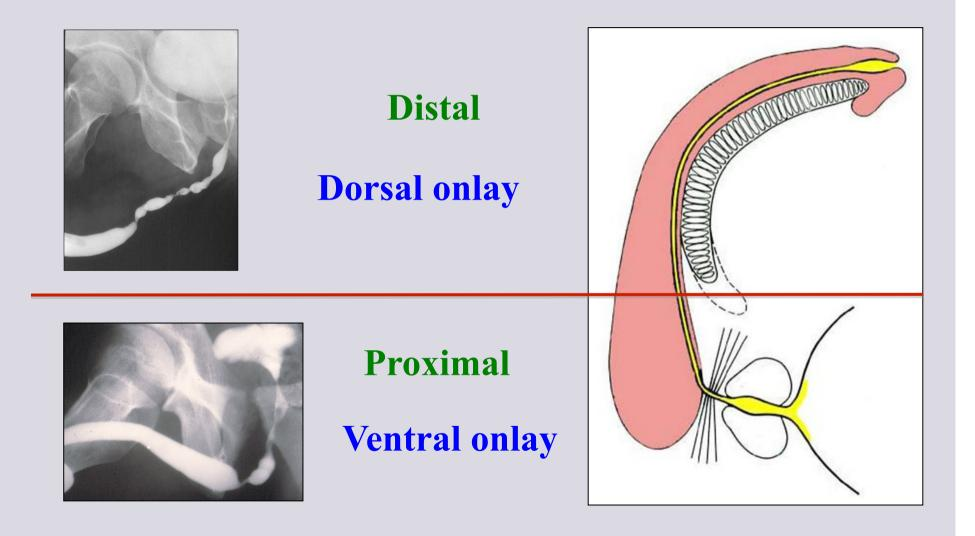

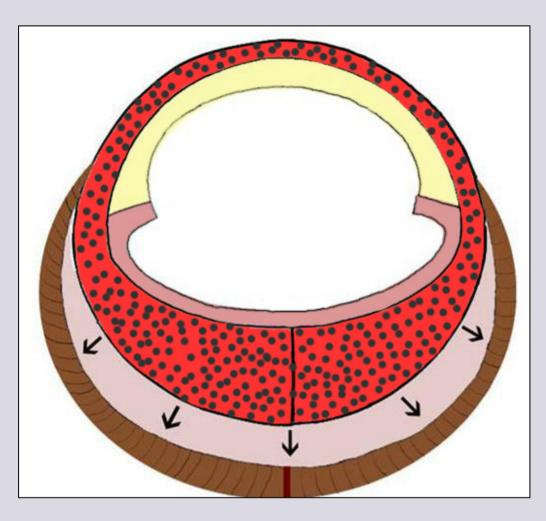

Muscle and nerve-sparing ventral onlay graft bulbar urethroplasty

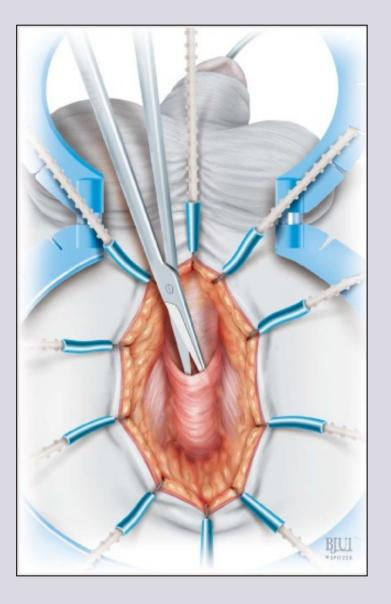

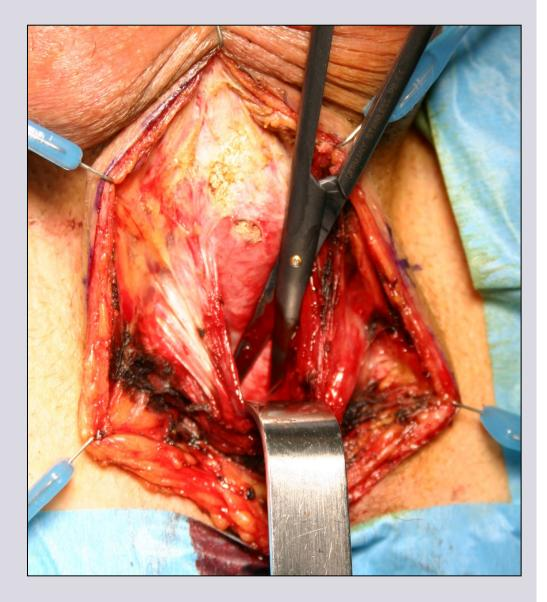

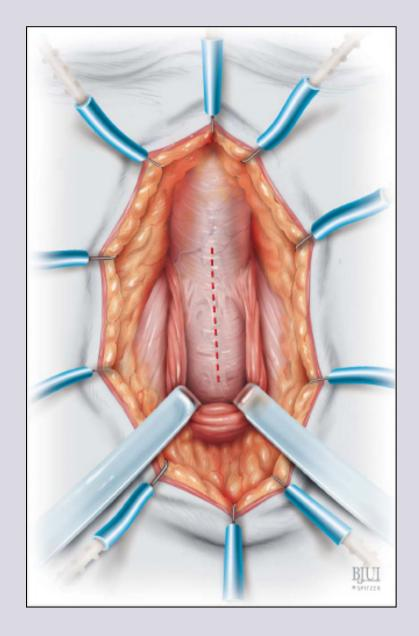

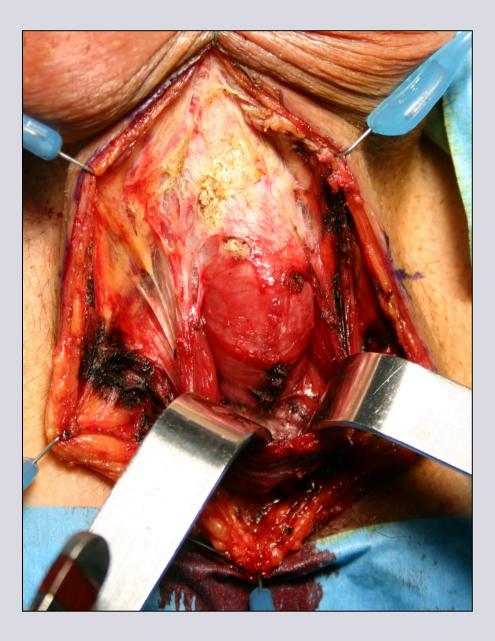

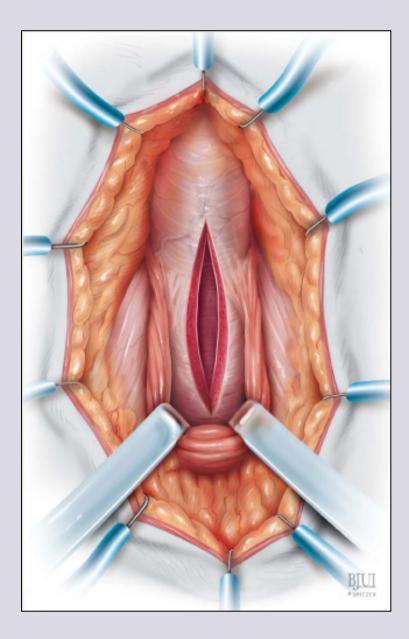

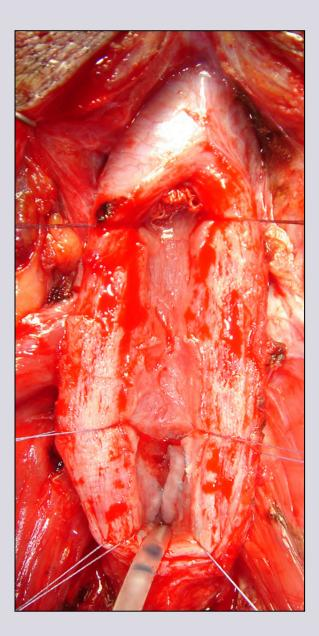

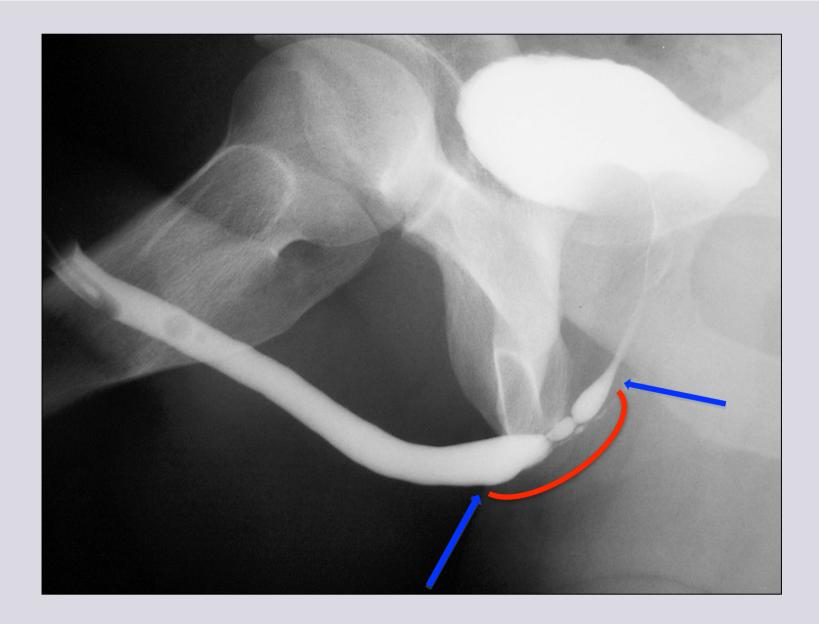

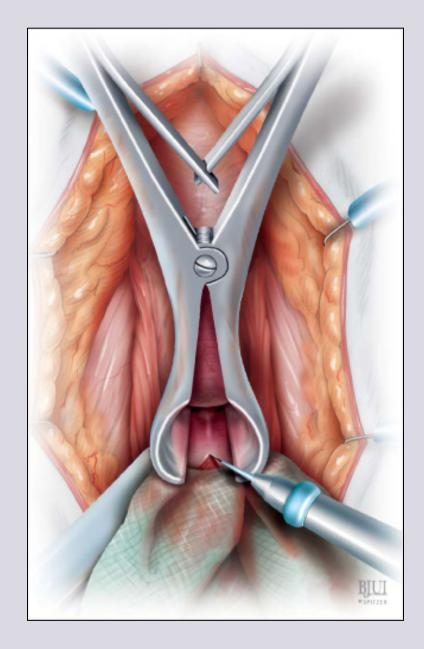

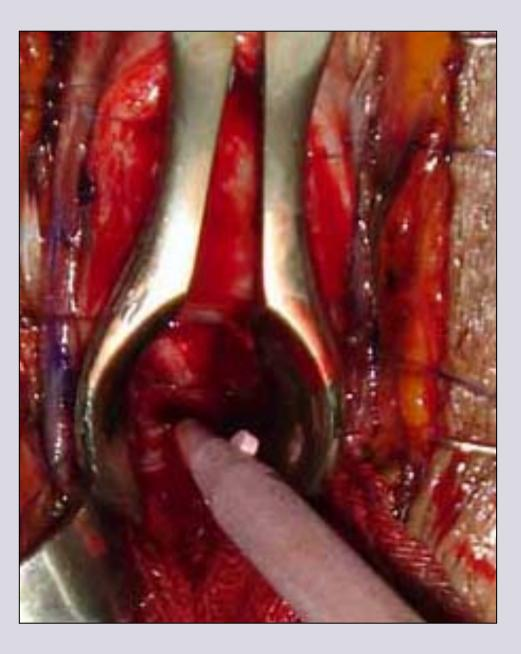

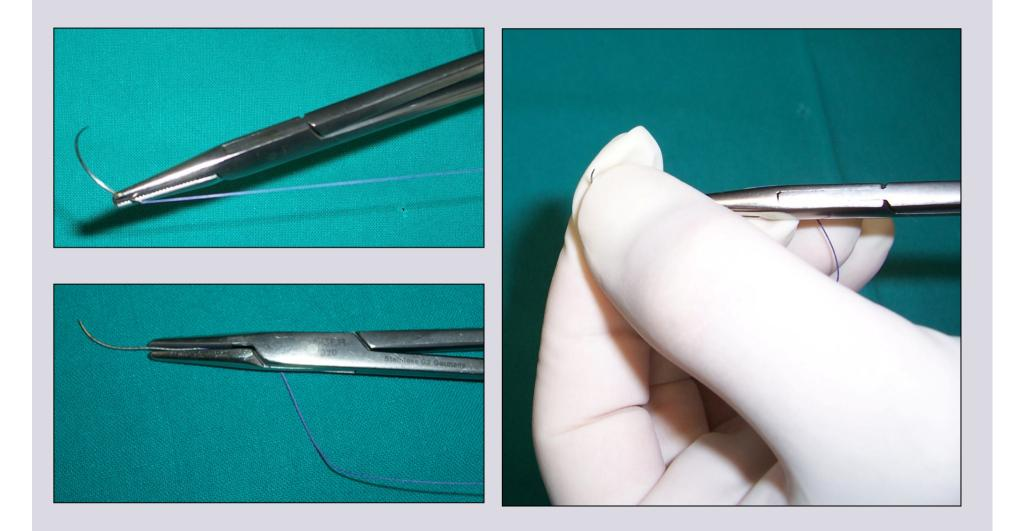

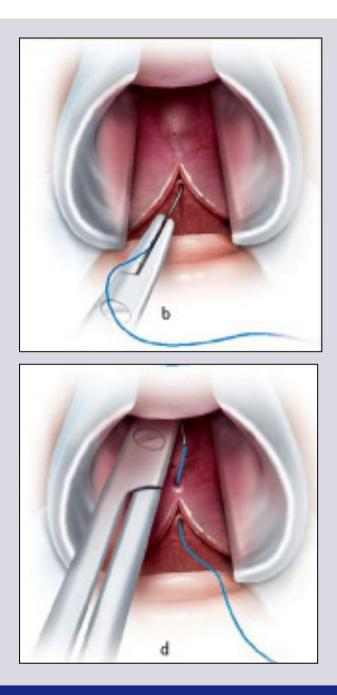

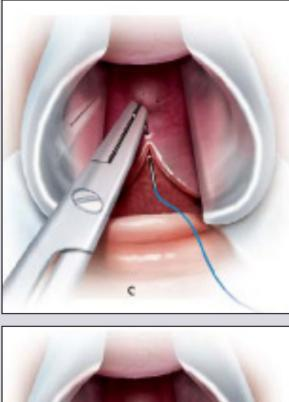

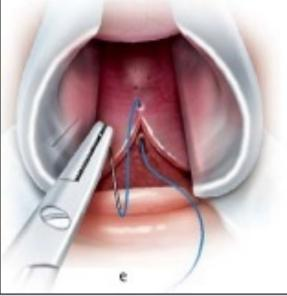

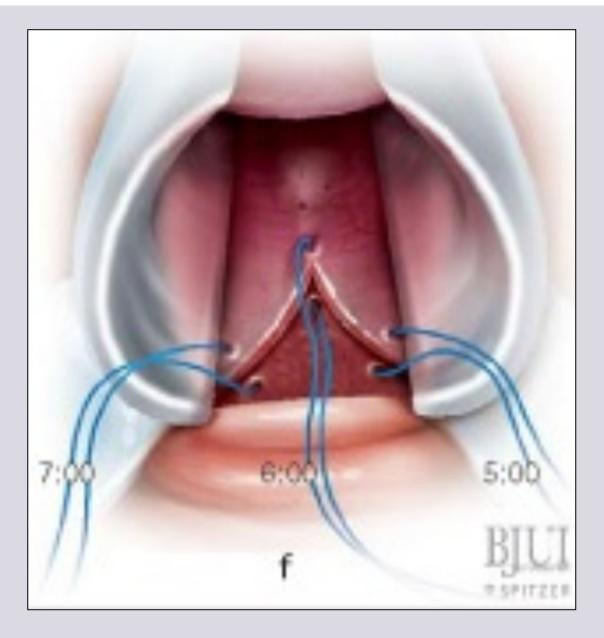

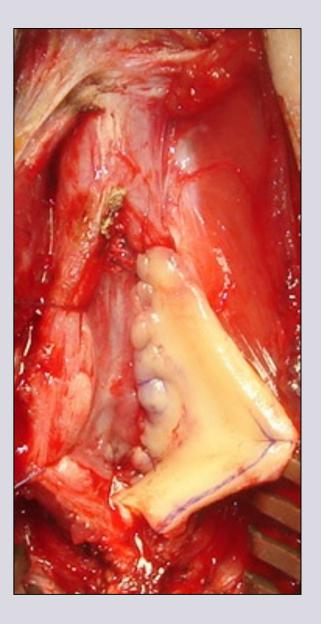

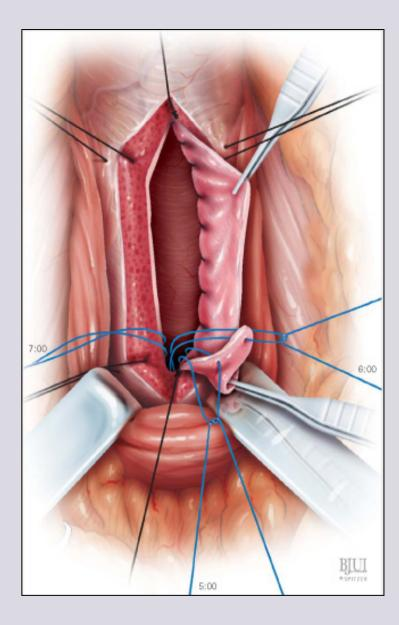

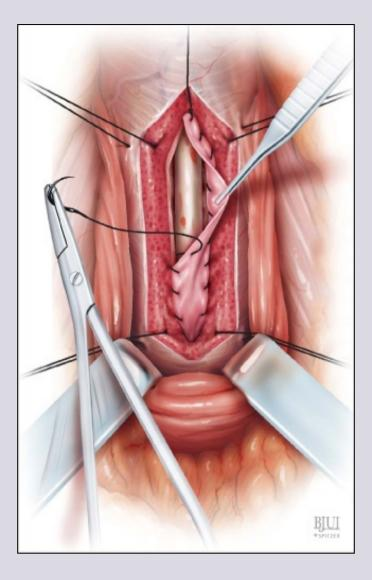

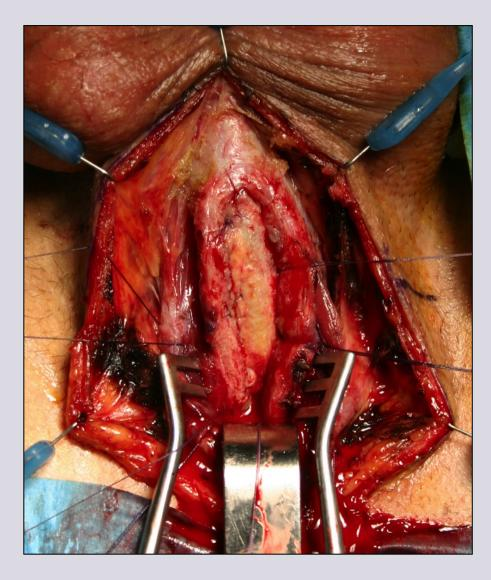

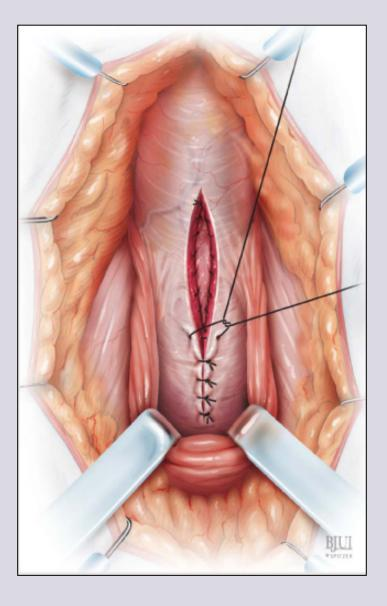

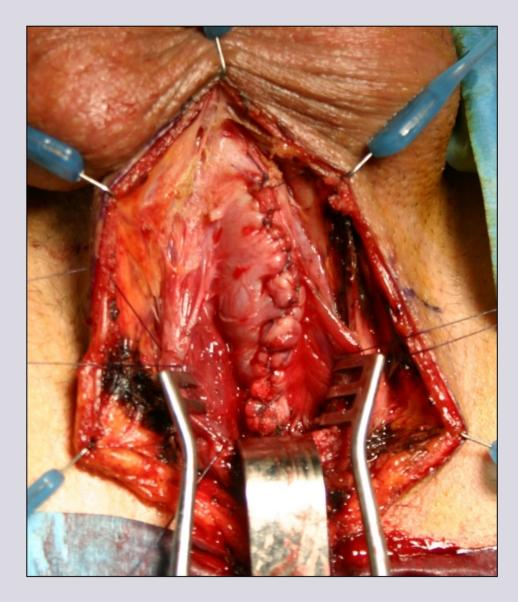

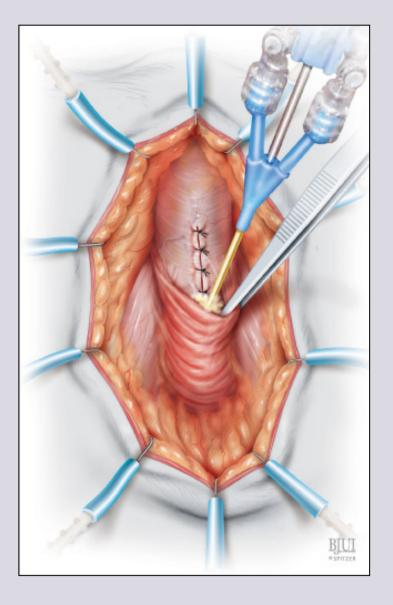

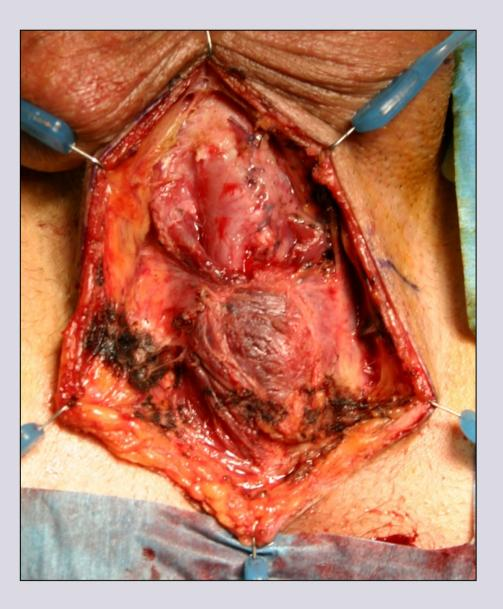

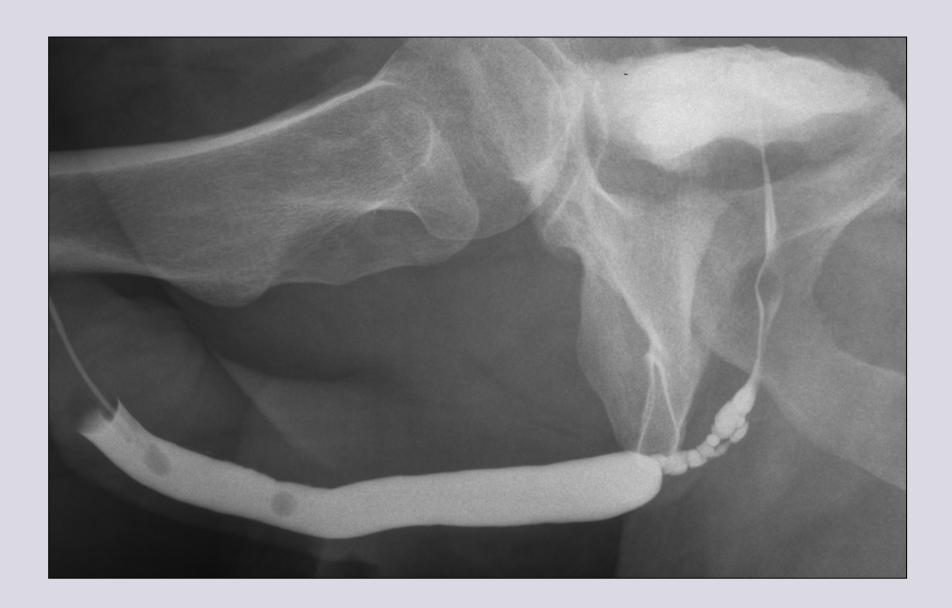

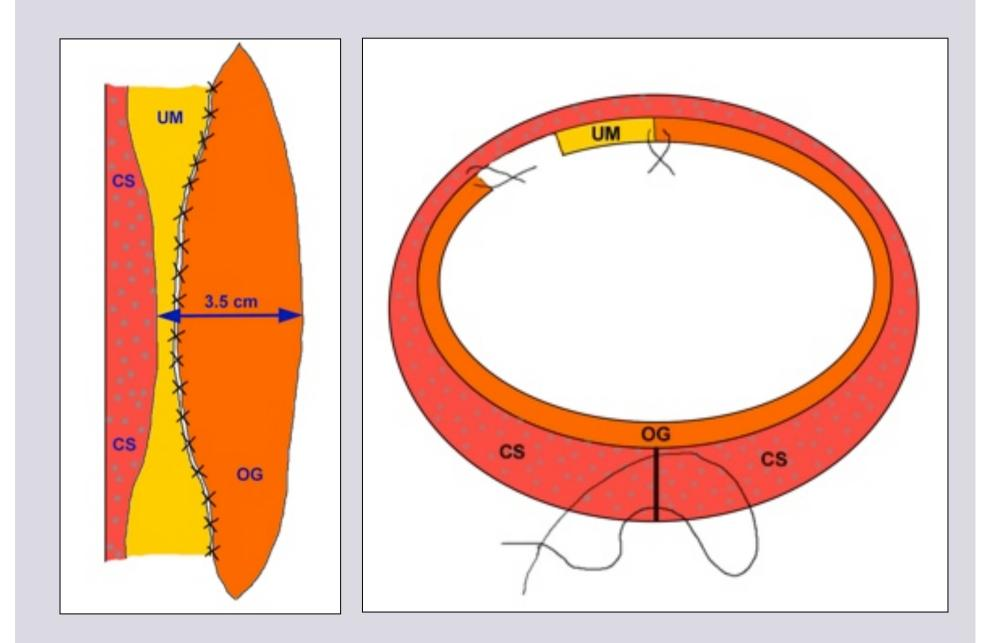

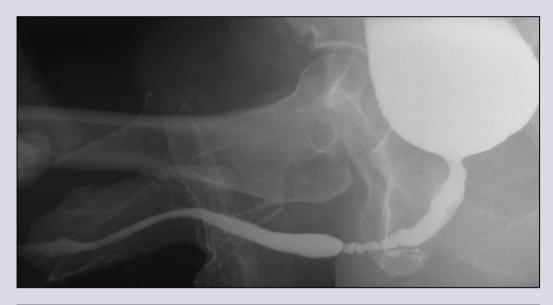

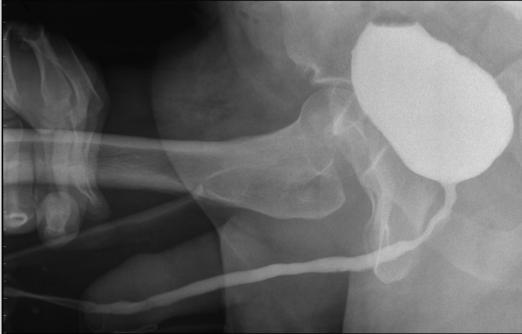

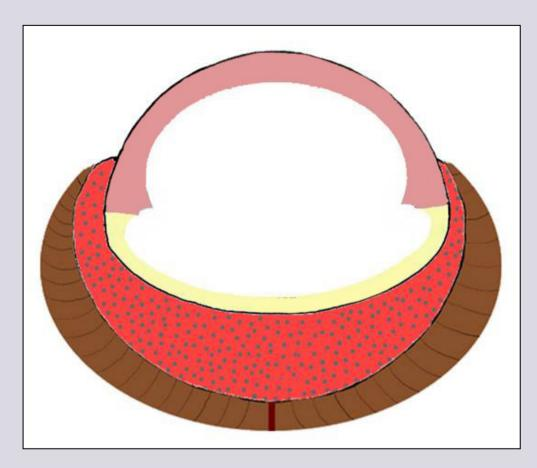

Muscle and nerve-sparing dorsal onlay graft bulbar urethroplasty

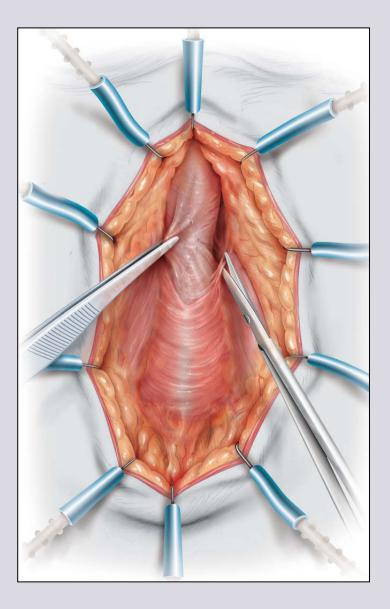

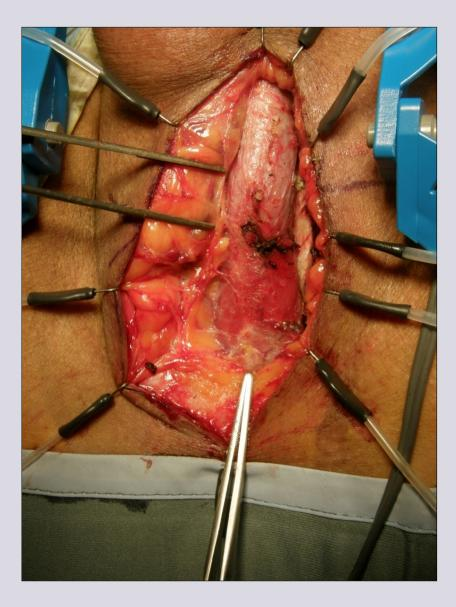

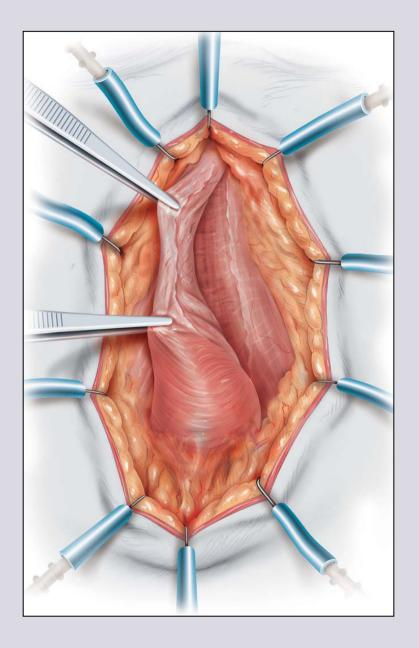

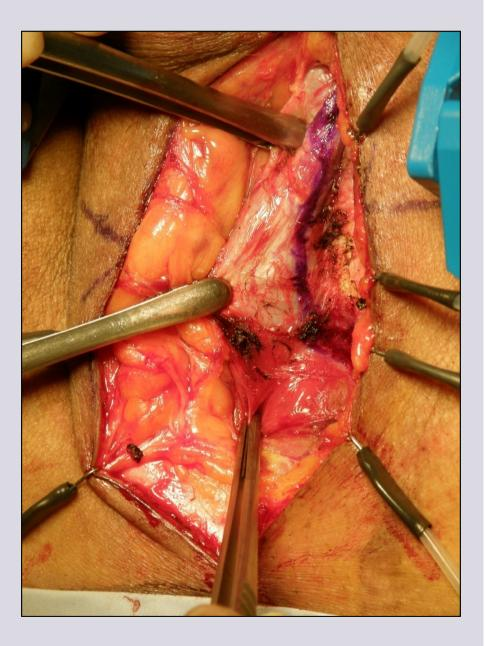

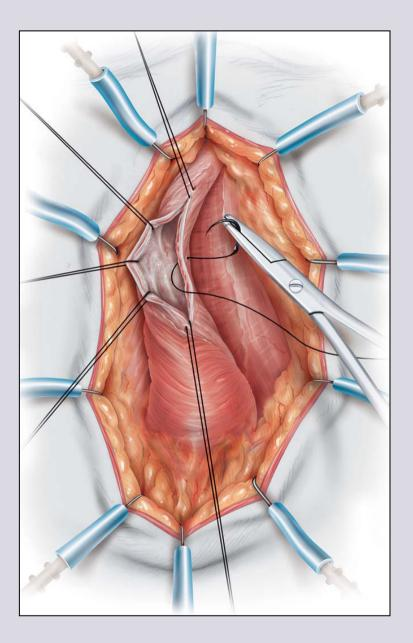

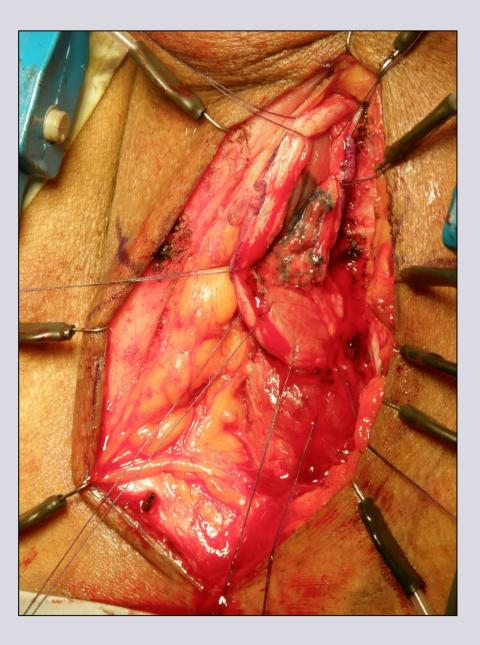

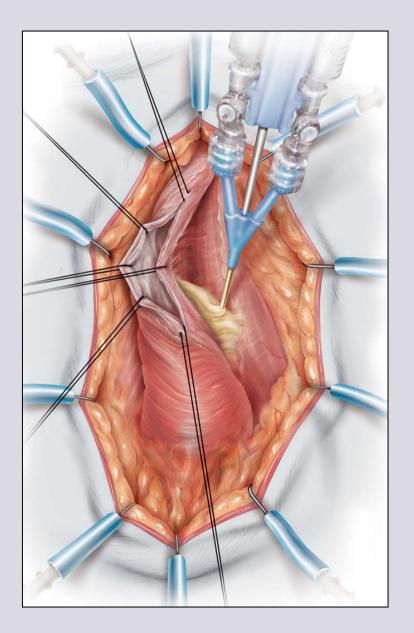

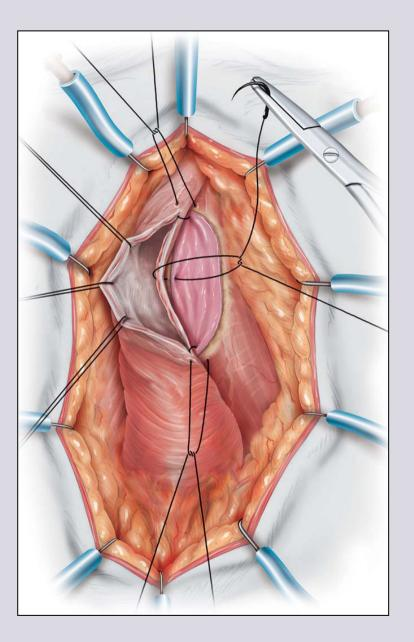

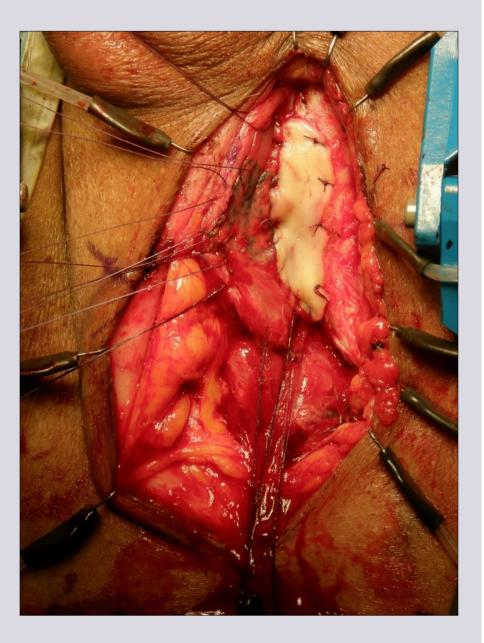

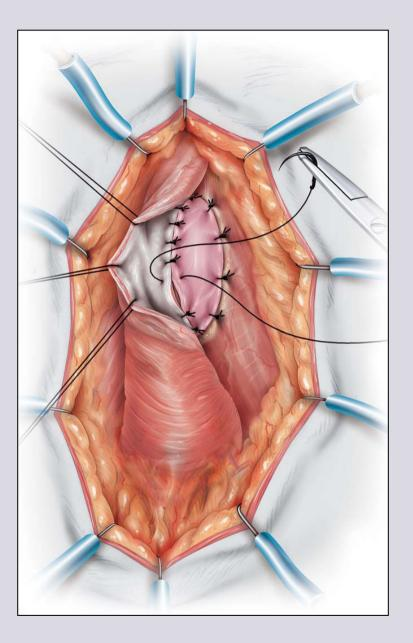

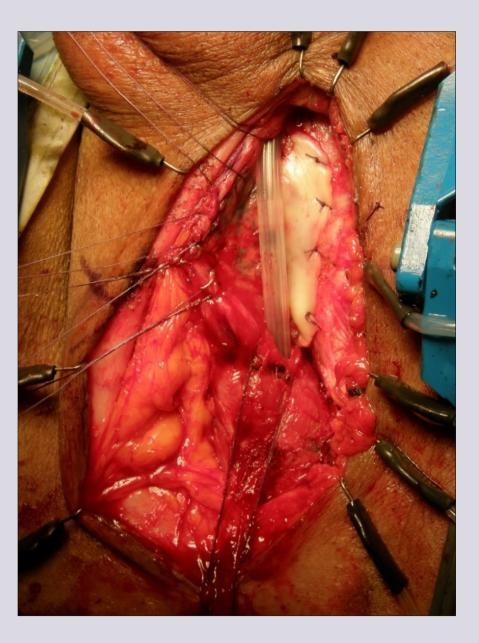

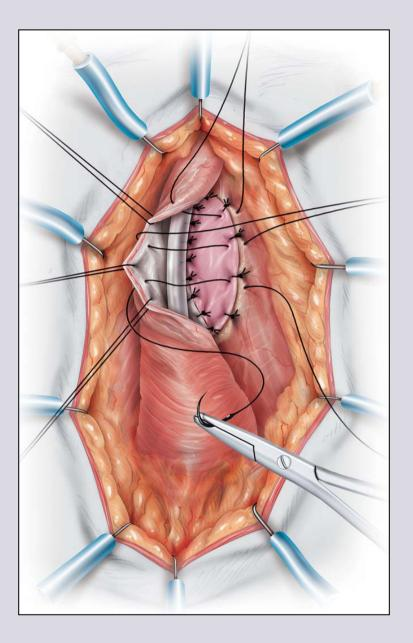

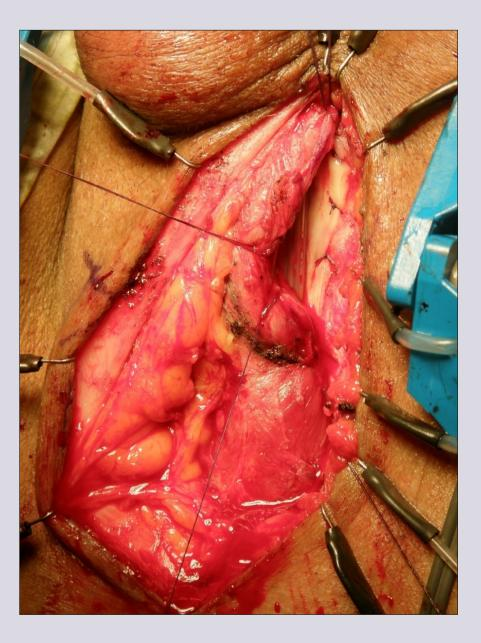

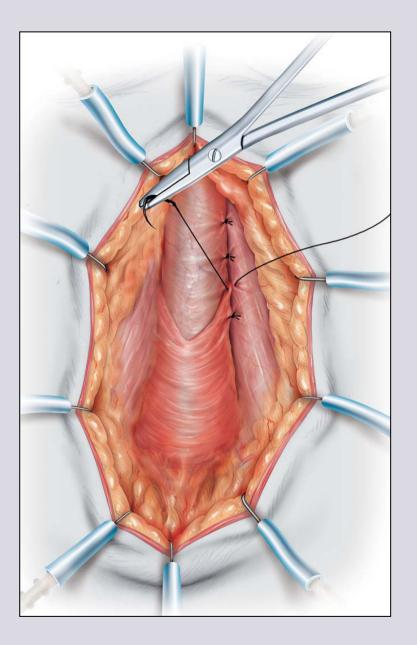

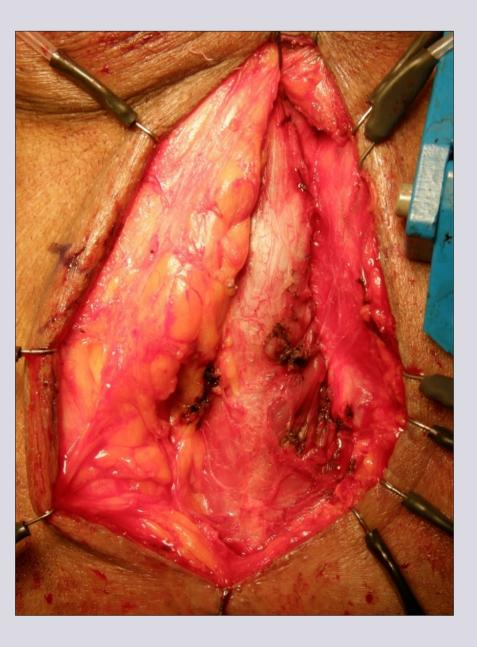

Reconstruction of the bulbar urethra after previous failed (dorsal or ventral) onlay urethroplasty

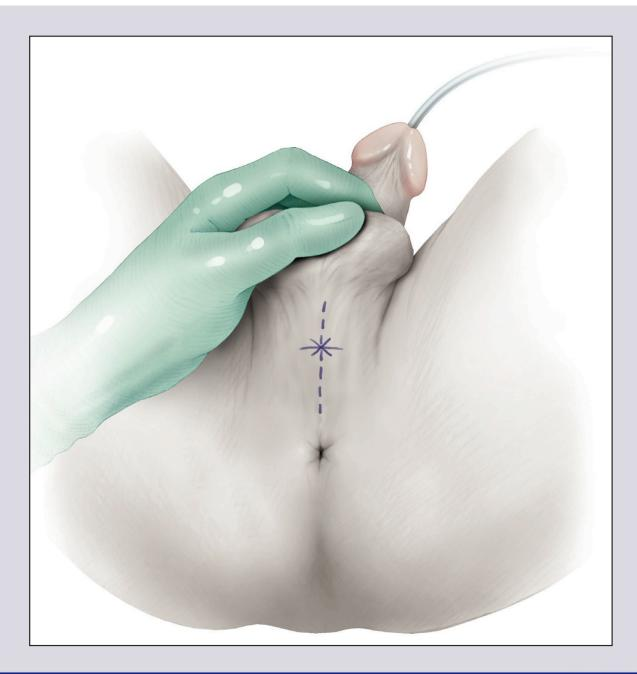

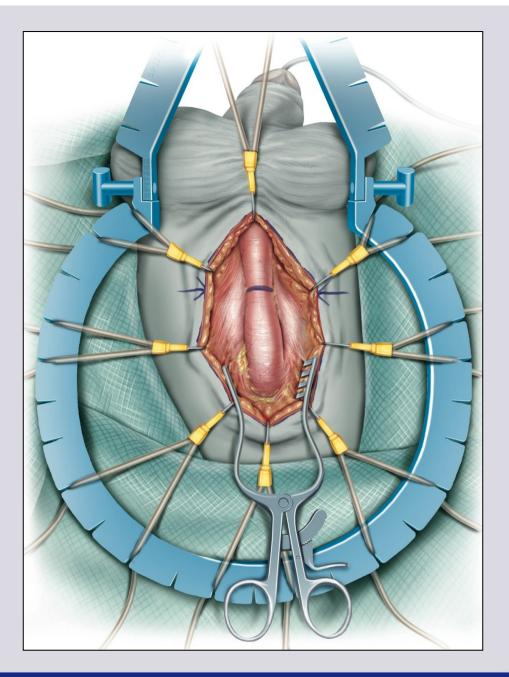

e-mail: info@urethralcenter.it

www.uretra.it Websites: www.urethralcenter.it

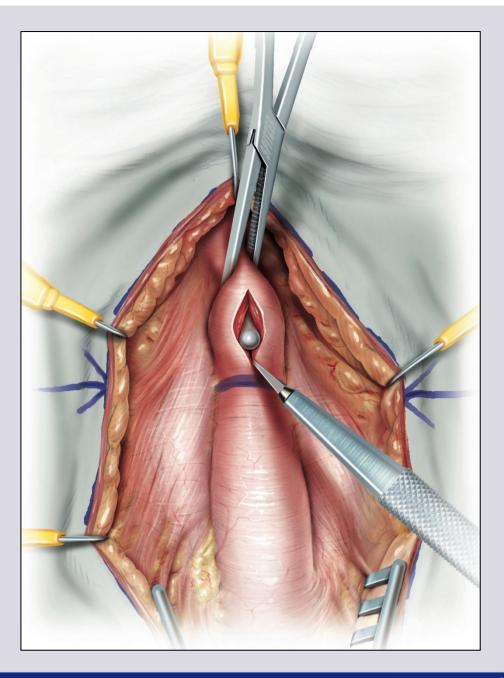

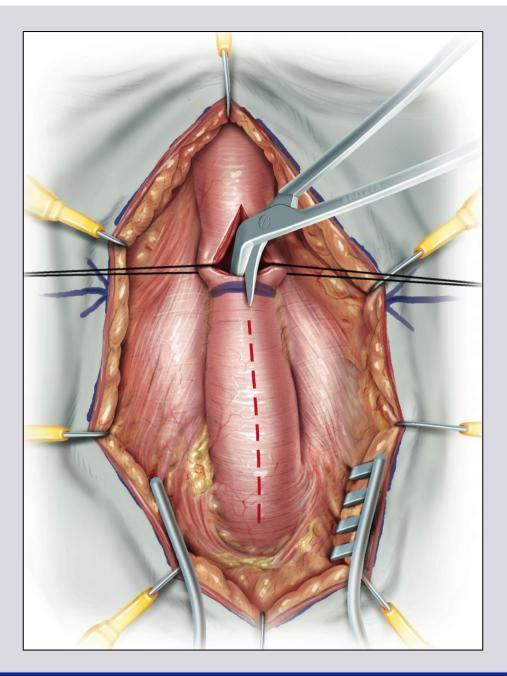

e-mail: info@urethralcenter.it

www.uretra.it Websites: www.urethralcenter.it

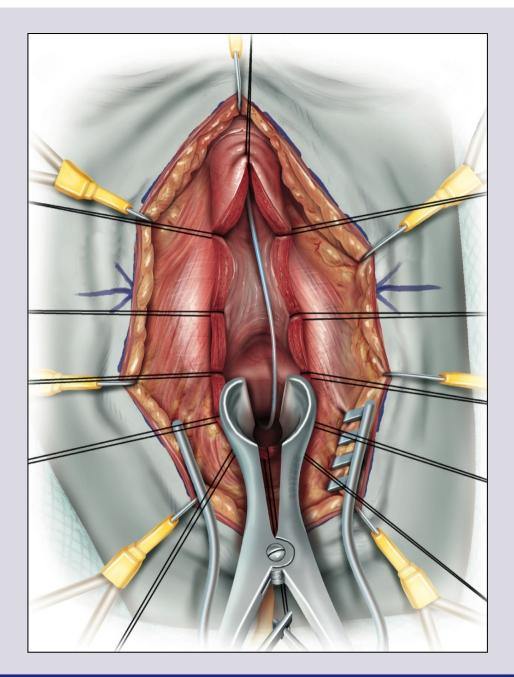

e-mail: info@urethralcenter.it Websites: www.uretra.it www.urethralcenter.it

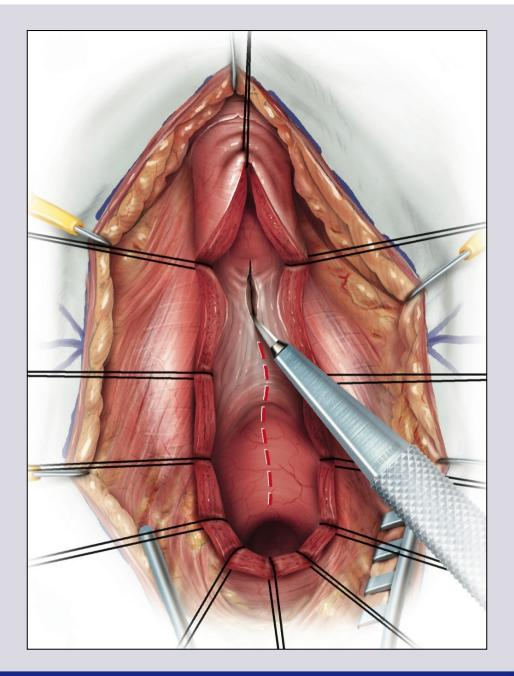

e-mail: info@urethralcenter.it

www.uretra.it Websites: www.urethralcenter.it

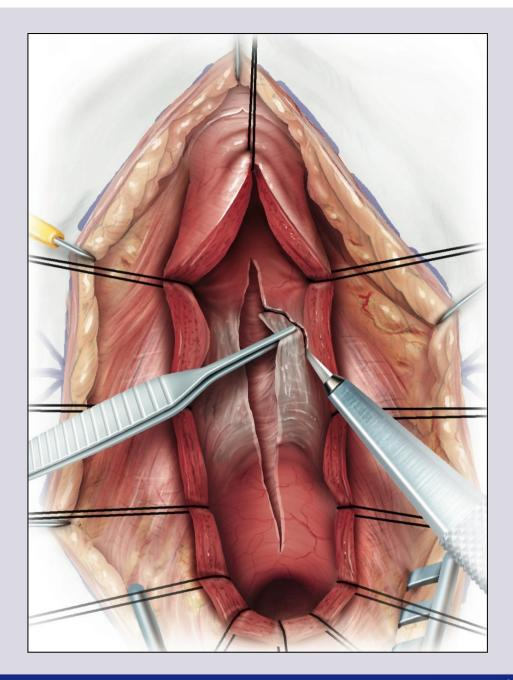

e-mail: info@urethralcenter.it Websites: www.uretra.it Websites: www.urethralcenter.it

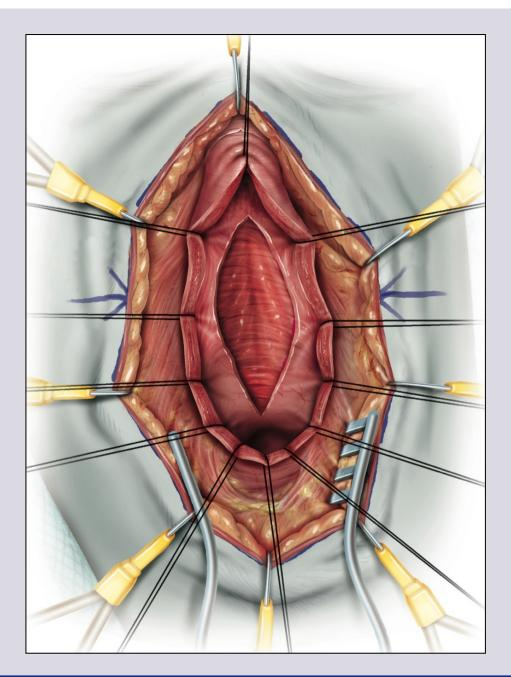

e-mail: info@urethralcenter.it

www.uretra.it Websites: www.urethralcenter.it

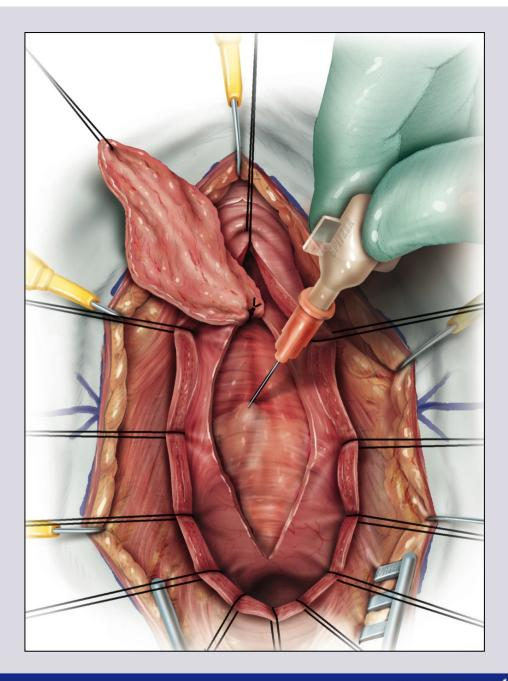

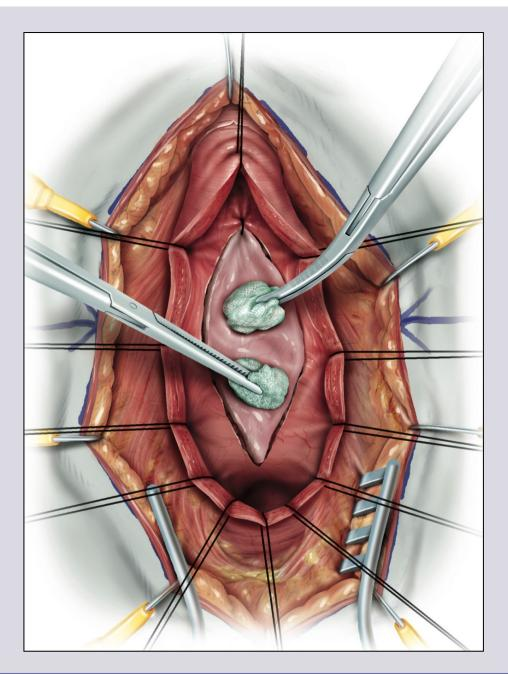

e-mail: info@urethralcenter.it

www.uretra.it Websites: www.urethralcenter.it

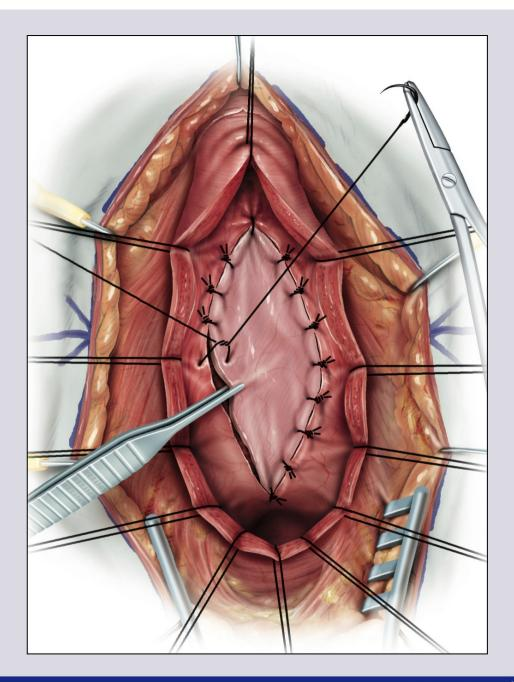

FR

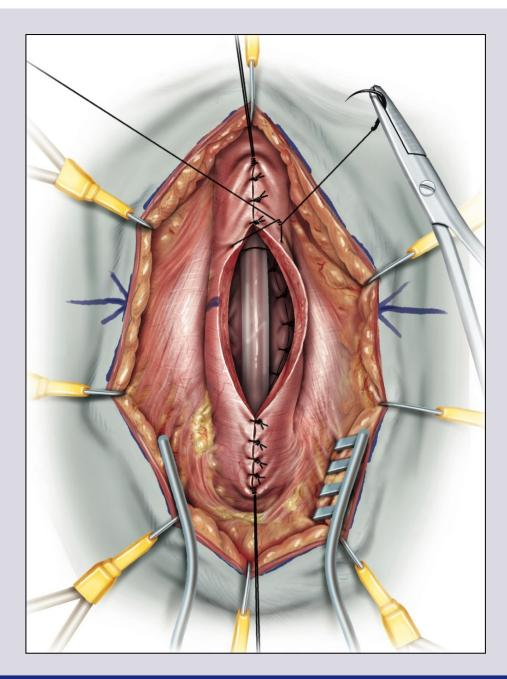

FR

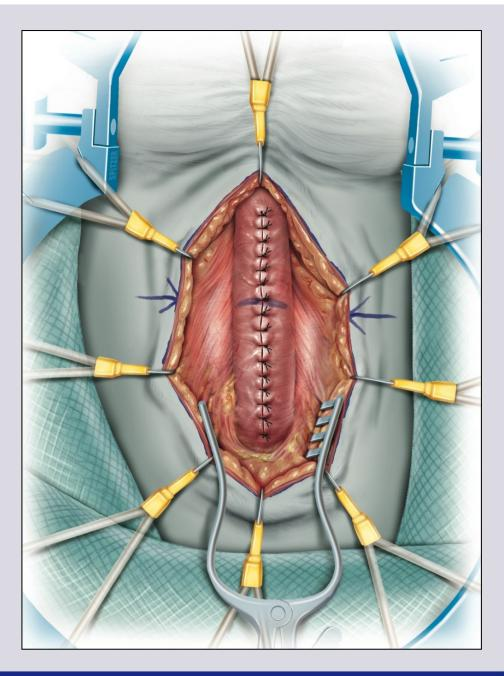

e-mail: info@urethralcenter.it

www.uretra.it Websites: www.urethralcenter.it

FR

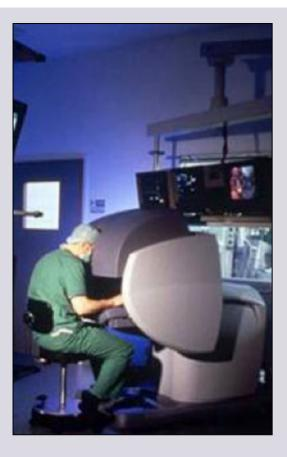

Conclusions

In the era of robotic surgery, it is also time to change urethral surgery!

Increase the use of minimally invasive techniques in urethroplasty, reducing the incidence of complications and improving patient quality of life.



e-mail: info@urethralcenter.it Websites:

www.uretra.it tes: www.urethralcenter.it